

Congenital pharyngeal teratoma associated with malposed palatine teeth

(A case report)

Maliheh Khoddami¹, Azita Mirchi², Ali Reza Mirshemirani³

- 1. Associate Professor of Pathology, Shahid Beheshti University of Medical Sciences.
- 2. Senior Resident of Pathology, Shahid Beheshti University of Medical Sciences, now working as General Pathologist.
- 3. Associate Professor of Pediatric Surgery, Shahid Beheshti University of Medical Sciences.

Abstract

Pharyngeal teratomas are rare. We present a mature solid teratoma (so called "hairypolyp") involving naso- and oro- pharynx in a female infant who presented with a gradually enlarging mass at the roof of the mouth since birth. The pharyngeal mass was protruding into the mouth through a palatine defect present posteriorly which was removed completely. Subsequently she developed malposed anterior palatine teeth and by 15 months of age three of them were extracted. No residual or recurrent tumor wasdetected by CT scan.

Key words: Teratoma, Hairy polyp, Pharynx, Malposed teeth, Palate

Introduction

eratomas are the most common congenital tumors. They are true neoplasms originating from pluripotent cells and are composed of tissues from all three germinal layers. Teratomas of head and neck are exceedingly rare and about 10% of teratomas are found in this area; nasopharynx and cervical region being the most common sites (1-6). Even if histologically benign, nasopharyngeal teratomas can cause considerable morbidity and mortality because of their location (6, 7). We describe

a case of congenital mature teratoma of nasoand oro- pharynx protruding into oral cavity who subsequently developed malposed teeth in anterior palate in addition to the normally placed anterior teeth. To the best or our knowledge, this association is not previously reported.

Case Report

A 45-day-old girl, the product of full term pregnancy born to a 24-year-old mother (G1 P1) by Cesarean section with birth weight of 3000 grs. The prenatal and postnatal courses were

Received: 20 February 2006 Accepted: 10 April 2006

E-mail: H_Khoddami@yahoo.com

^{*}Address communications to:Maliheh Khoddami,Emam Hossein Hospital,Shahid Madani (Nezam Abad) street,Tehran, IRAN

uncomplicated and no mass was detected at birth. She was noted to have a mass at the roof of the mouth (Figure 1) a few days after birth with gradual enlargement causing impaired feeding and respiration. She was referred to Mofid Children's Hospital. Examination revealed hypertelorism and defective palate with a large 5-cm mass protruding through the defect. CT of head and neck demonstrated a soft tissue tumor in oroand naso- pharynx with a focus of calcification resembling a tooth (Figure 2). CT of brain was normal and no other abnormalities were noted. The mass was completely removed.

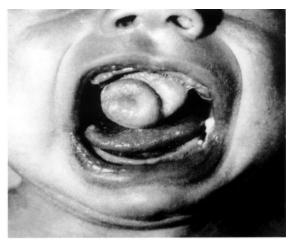

Figure 1: Gross appearance: a mass protruding from palate

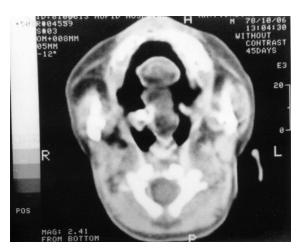

Figure 2: CT scan

The resected tumor was a 5.5x2x1.5 cm elastic-firm tan tongue-like tissue with smooth surface covered on one side with numerous fine and coarse hair (oral side). A 1.5x1.5x0.7 cm

nodule was present at the periphery containing a fully developed single-root tooth as well as a transparent 1cm mucin-containing cyst. Microscopic examination showed a disorganized combination of mature mucin secreting glands, neural tissue, adipose tissue, skeletal muscle, and bone covered with skin (Figure 3). No immature component was present. The patient's parents refused to do genetic studies.

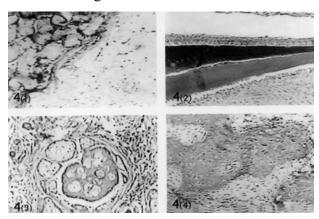

Figure 3: Microscopic appearance (H&E, X 200):

- (1) mucin secreting glands and mature fat
- (2) tooth structure
- (3) skin adnexae
- (4) bone trabecula

Postoperative course was uneventful with improvement of respiratory and feeding problems. When she was referred to the hospital at age 15 months, in addition to her normally placed anterior teeth, she had already developed

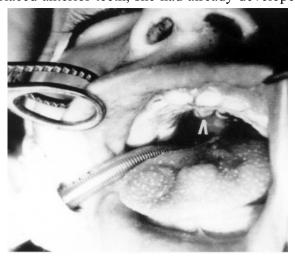

Figure 4: Malposed palatine tooth (arrowhead)

two malposed teeth in the palate which were extracted in the small city where she lived. On physical exam she was well nourished and well developed. The palatine defect was reduced in size dramatically and another tooth was present in anterior palate (Figure. 4). Nasal passage was patent. CT scan revealed no evidence of residual or recurrent tumor.

Discussion

A female infant with congenital mature pharyngealteratomaispresentedwhosubsequently grew malposed palatine teeth. Teratomas are the most common congenital tumors. About 50% occur in sacrcocoxygeal region. Ovaries, testes, mediastinum and neck are other common sites (6). Head and neck teratomas are relatively rare comprising about 10% of teratomas (1-7). In oral cavity, they are usually congenital and extend through cleft palate from the pituitary area via Rathke's pouch. Some rare reported locations of teratoma include nasal cavity (3), tonsil (8) and auricle (9). Teratomas are more common in female (1, 2, 4, 10). When present during early childhood, they are usually benign (1, 5). As most reported cases, our patient is female and the tumor is benign.

Tharrington et al presenting a case of nasopharyngeal teratoma in his review of 850 patients with teratoms, only one had na sophary ngeal and two had nasal-nasopharyngeal tumors (2, 6). So-called hairy polyp (dermoid) is a teratoid lesion and was first described by Brown-Kelly in 1918 (11). It is described in nasopharynx and oropharynx (12) as a solid polyp lesion covered by skin with hair and sebaceous glands and consists mainly of fibro adipose tissue, vascular tissue, foci of smooth and striated muscle, bone or cartilage and glandular tissue (12). In our case the tumor was composed of a fully developed single-root tooth and disorganized mixture of mature mucin secreting glands, neural tissue, adipose tissue, skeletal muscle, and bone covered with skin. In infants, nasopharyngeal teratoms can present with a variety of signs and symptoms,

but most are related to upper airway obstruction (3, 7, 8, 10, 13). Other modes of presentation include dysphasia and failure to gain weight or simply an obvious mass (6). Our case was noted to have and oral mass causing respiratory and feeding problems. Teratomas have higher incidence of maternal polyhydramnios, preterm birth, need for emergency airway management and associated congenital abnormalities (7). Associated congenital anomalies reported in the literature include inguinal hernia, umbilical hernia, hydrocele, cleft palate, lobulated tongue, lingual hamartoma and pituitary duplication (7, 14-16).

This case is interesting, because there is no previous report on association of congenital pharyngeal teratoma and malposed palatine teeth; the tooth growth is most likely due to misplaced tooth buds. Since nasopharyngeal teratomas can cause considerable morbidity and mortality because of their location (6,7), careful examination of the newborns may reduce the chances by early detection and surgical intervention, particularly when the intra oral tumor is too small to cause any signs or symptoms at birth, as in our case.

knowledgement

We thank Ms. Mahnaz Khadem Hosseini for typing the manuscript.

References

- 1. Kountakis SE, Minotti AM, Maillard A, et al. Teratomas of the head and neck. Am J Otolaryngol 1994 14: 292-6
- 2. Ferlito A, Rinaldo A. Developmental lesions of the head and neck. In: Barnes L eds. Surgical Pahtology of the Head and Neck. 2nd ed. New York: Marcel Dekker; 2001 1649-71.
- 3. Sreetharan SS, Prepageran N. Benign teratoma of the nasal cavity. Med J Malaysia 2004 59: 678-9
- 4. Cay A, Bektas D, Imamoglu M, Bahadir O, Cobanoglu Y, Sarihan H. Oral teratoma: a case report and literature review. Pediatr Surg Int 2004 20: 304-8
- 5. Anderson PJ, David DJ. Teratomas of the head and neck region. J Craniomaxillofac Surg 2003 31: 369-77

- 6. Tharrington CL, Bossen EH. Nasopharyngeal teratomas. Arch Pathol Lab Med 1992 116: 165-7
- 7. Coppit GL 3rd, Perkins JA, Manning SC. Nasopharyngeal teratomas and dermoids: a review of the literature and case series. Int J Pediatr Otorhinolaryngol 2000 52: 219-27
- 8. Parvathidevi GK, Belagavi CS, Shibaprakash V, Jyothi Swaroop R. Teratoma of palatine tonsil in a neonate. Indian J Pediatr 2005 72: 367
- 9. Nasir S, Aydin A, Karahan N. Auricular teratoma: report of a case and review of rare sites. Scand J Plast Reconstr Surg Hand Surg 2006 40: 57-9
- 10.Ulger Z, Egemen a, Karapinar B, Veral A, Apaydin F. A very rare cause of recurrent apnea: congenital nasopharygeal teratoma. Turk J Pediatr 2005 47:266-9
- 11. Brown-Kelly A. Hairy or dermoid poly of the pharynx and nasopharynx. J Laryngol Otol 1918 33: 65-70
- 12. Franco V, Florena AM, Lombardo F, et al. Bilateral hairy polyp of the oropharynx. J Laryngol Otol 1996 110: 288-90
- 13. Pilch BZ. The nasopharynx and waldeyer's ring. In: Plich BZ eds. Head and Neck Surgical Pathology. 1st ed. Philadelphia: Lippincott Williams & Wilkins; 2001 157-94.
- 14. Lalwan AK, Engel TL. Teratoma of the tongue: a case report and review of the literature. Int J Ped Otolaryngol 1992 24: 261-8
- 15. Noguchi T, Jinbu Y, Itoh H, Matsumoto K, Sakai O, Kusama M. Epignathus combined with cleft palate, lobulated tongue, and lingual hamartoma: report of a case. Oral Surg Oral Med Oral Pathol Oral Radiol Endod 2006 101: 481-6
- 16. Huisman TA, Fischer U, Boltshauser E, Straube T, Gysin C. Pituitary duplication and nasopharyngeal teratoma in a newborn: CT, MEI, US and correlative histopathological findings. Neuroradiology 2005 47: 558-61