# **Original Article**

# Immunohistochemical Detection of the Human Herpes Virus 8 (HHV8) Latent Nuclear Antigen-1 in Kapasi Sarcoma Cases

Zahra Safai Naraghi<sup>1</sup>, Shahram Saberi<sup>1</sup>, Ali Granser<sup>1</sup>, Vahid falah azad<sup>2</sup>

Dept. of Pathology, Tehran University of Medical sciences, Tehran, Iran.
Noor Pathobiology Lab, Tehran, Iran

#### ABSTRACT

*Background and Objectives:* The molecular genetic of the human herpes virus 8 (HHV8) has now been characterized the pathogenesis of kaposi sarcoma (KS). This study attempted to determine the rate of HHU-8 infection in KS in an Iraniann cross sectional study.

*Method & material:* In this cross-sectional study, we used paraffin-embedded specimens of 54 clinically well-characterized kaposi sarcoma cases. Routine streptavidin- biotin- peroxidase immunostaining with diaminobenzidine was performed on paraffin-embedded tissue of 54 KS cases using a monoclonal antibody directed against the c-terminum of the latent nuclear antigen-1 molecule of HHV-8 (colone 13B10; Novocastra) at 1:50 dilution.

**Result:** Positive HHV8 nuclear staining was detected in the nuclei of the spindle cells and endothelial cells of the vascular channels in about 88.9%. (48/54) of all cases and in 90.56% (48/53) of cases with presence of residual tumor in specimen (1 of 54 paraffin blockes has no residual tumor). HHV8 was detected in higher percentage in plaque and nodule stage rather than patch stage with p=0.035. HHV 2 was detected in lesser percentage in lesion of hand and trunk rather than other sites with p=0.042. There was no significant difference in HHV8 positivity between the presence of HHV8 and age, gender and history of immunosuppression.

*Conclusion:* Immunohistochemical detection of LANA HHV-8 is helpful in diagnosis of suspicious cases of KS, specially in lesion of plaque and nodule stage that are not located only in hand or trunk.

Keyword: Human Herpes virus 8, LNA-1 Antigen, Kaposi Sarcoma

Received: 8 June 2010

Accepted: 9 September 2010

Address communications to: Dr Shahram.Saberi, Department of Pathology, Tehran University of Medical sciences, Tehran, Iran. Email: sh\_saberi\_ap\_cp@yahoo.com

### Introduction

Kaposi Sarcoma (KS) composed of vessels and spindle-shaped cell, was first described by Kaposi in 1872 as idiopathic multiple pigmentsarcoma of the skin (1). KS in an invasive vascular neoplasm characterized by proliferation of angular vessels in the from of vascular splits in dermis(2). It classified as classic, African, Iatrogenic and AI DS related (3,4).In classic KS the disease manifest itself by multiple dermis blue plagues or nodules starting on the feet and leg. The histologic features of KS are identical of it<sup>s</sup> clinical forms(5).

Microscopically three feature are seen as early(patch),plaque and nodule stage ; in early or patch stage an irregular dermal proliferation of jagged thin walled vascular channels is noted, in plaque stage of KS presence of cellular fascicles with a largely spindle cell is seen, and in the nodular stage a mass of fusiform neoplastic cell which form interlacing bundles is evident and slit-like spaces are scattered throughout the tumor , yielding a sieve-like appearance(6). The most typical feature of KS is the presence of spindle cells forming slits containing red blood cells (7).

In 1994, Chang *et al.* identified DNA belonging to a novel virus in tissue affected by KS. His virus, human herpes virus type-8 (HHV-8) was originally known as KS-associated herpes virus(KSHV) (8). As whit other cell-transforming DNA viruses, infection with HHV-8 alone is probably not sufficient for the development of KS, additional cofactor are probably required (9). Further, the explosive incidence of HIV-associated KS in early 1980s result from colling epidemics of HIV and HHV-8 infection in homosexual and bisexual communities (10).

It is believed to be necessary but not sufficient to cause the disease, with other factors (such as immunosuppression) probably playing a major contributory role. Parenthetically, HHV-8 is also involved in the pathogenesis of multicentric Castleman's disease and primary effusion lymphoma (11-14). The most important recent development in this field has been the discovery that a new human herpes virus (HHV-8) is present in almost 100% of KS lesions, whether I-IIV-related, classic, endemic, or iatrogenic (12).

The aim of this study was to assess the rate of HHV 8 infection in an Iranian series of KS cases using an immunohistochemical method and an available antibody against the HHV 8 latent nuclear antigen-1 (LANA-1).

# **Methods and Material**

**Material**: Paraffin embedded specimens of 54 clinically well-characterized KS cases were studies.

Immunohistochemistery: Paraffin sections were cut of 4 µm, mounted on 5-aminopropyltriethoxylin (AAS) coated slides and allow to dry overnight. The sections were dewaxed in xylene and treated with microwave heating at 60°C for 20 min in a Citrate buffer (2.1 g/1000 ml; pH 6.01) for antigen retrieval after blocking of endogenous peroxidase, the sections were washed in phosphate- buffer saline (PBS), and non-specific binding of secondary antibody was blocked with normal serum. Routine streptavidin- biotin- peroxidase immunostaining with diaminobenzidin was applied to the sections followed by overnight incubation with a murine monoclonal antibody directed against the cterminum of the latent nuclear antigen-1 molecules of HHV 8 clone 13B10; novocastra of 1:50 dilution. Cells were classified as positive for HHV 8 when there was nuclear staining.

#### Statistical analysis

Correlation between HHV 8 immunostainig and clinicopathological features were analyzed using chi-squared ( $x^2$ ) contingenCy test and fisher>s exact test. Only *P* value of less than 0.05 was considered as significant.

# Results

HHV 8 was detected in the nuclei of the spindle cells and endothelial cells of the vascular channels of infected KS lesions(Fig.1,2). The lesions that are

positive show nuclear staining in at least 5% of the lesional cells. Positive HHV 8 nuclear staining was detected in about 88.9% (48/54) of all cases and in 90.56% (48/53) of cases in which the residual tumor was present (1 of 54 cases has no residual tumor). 14.8%(8/54) has history of renal transplantation and all of which showing positive result. The median age of positive and negative cases is 61.2 and 57.8 respectively.

There was significant difference between stage and site of the lesions and positive immunobistochemical staining for HHV 8.

HHV 8 was detected in 69.23% of patch stage, 95.24% of the plaque stage and 95% of the nodule

stage with significant higher percentage in plaque and nodule stage (P value= 0.035) (Table 1).

HHV 8 was detected in 66.67% of the lesions that present only in upper extermity , 94.44% of lesion that present only in lower extremity, 50% of lesions present only in trunk, 80 lesions that involve whole of body and 100% lesions that involve both upper and lower extremity, with significant lesser HHV 8 positive percentage in only upper extremity and only trunk lesions (*P* value= 0.042). However there was no significant difference in HHV 8 positivity between the presence of HHV and age, gender and history of immunosuppression (*P*= 0.661), 0.574 and 0.279 respectively) (table 2).

Table 1: Immunohistochemical detection of HHV 8 in different stage	2S
--	----

Pathological	No, of cases	HHV 8 immunodetection	
subtypes		positive	negative
Patch	13	9	4
Plaque	21	20	1
Nodule	20	19	1

Table 2: HHV8 expression in KS and correlation with clinical and pathological features

No,	HHV 8 immunodetection	
of cases	positive	negative
41	37	4
13	11	2
3	2	1
36	34	2
4	2	2
5	4	1
6	6	0
8	8	0
	of cases 41 13 3 36 4 5 6	of cases     positive       41     37       13     11       3     2       36     34       4     2       5     4       6     6

76 Immunohistochemical Detection of the Human Herpes Virus 8 ...

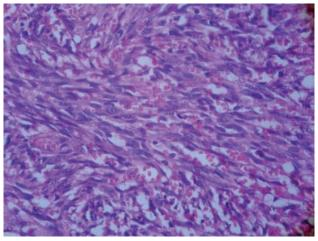

**Fig. 1:** H & E staining of kaposi sarcoma ×40 objective (nodular stage , mass of fusiform neoplastic cell forming interlacing Bundles)

# Discussion

In this study we have shown that HHV-8 infection can be detected by immunohistochemistery in the majority of KS lesions as other studies (2-4), (Table 1).

The plaque and nodule stage have significant higher percentage of immunohist-ochemical staining for HHV-8 than patch stage, also lesions that are present only in hand or trunk has significant lesser percentage of positivity for HHV8 immunohistochemical staining than other sites(Table 2).

Because of lesser percentage of positivity in patch stage than plaque and nodule stage there is questionable sensitivity for this method to confirmation the diagnosis of lesions in patch stage and the lesion involve only hand or trunk that does not show in other studies (5,6). Holger et al. reveal that none of the angiosarcoma cases and none of the negative control samples (juvenile haemangiomas) revealed positive immun-ohistochemical staining with the LANA-1 antibody. In contrast, HHV-8 LANA-1 was clearly detected in all analyzed cases of KS and multicentric Castleman's disease. These results were confirmed by PCR assay at the DNA level (5). Angela et al. detected HHV-8 in 78 percent of 37 cases of KS by immunohistochemical method (6). Both of these studies say that the immunohistochemical staining for LANA of HHV-8 is sensitive to confirmation the diagnosis of KS in patch stage, and limits the study only to

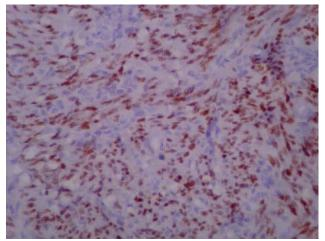

**Fig. 2:** Immunohistochemical staining of spindle cell nuclei with HHV 8- LANA-1 ×40 objective

cutaneous and extracutaneous site, but in our study this sensitivity about patch stage is in question and we limits the site of study to upper extremity, lower extremity, whole of body, trunk and upper and lower extremities and we show that the sensitivity of this method is in question in lesion that involve only trunk or hand.

We do not access to PCR method to confirmed our negative result in patch stage about HHV-8 compared to Angela *et al.* and Holger *et al.* that use this method, that limits our study. There is no significant difference about the result of our study compare to other studies regarding other stage (except patch stage) and other site(except lesion involving only hand or trunk). There was no significant correlation between the presence of HHV8 and age, gender, and history of immunosuppression similar the results of other studies (15-17).We could not find any study that call in question the pathogenesis of HHV-8 in KS cases (18-20).

#### Conclusion

Our study showed that the immunohistochemical detection of latent nuclear antigen-1 of HHV-8 was helpful in confirm and diagnosis of suspicious cases of KS specially in lesion of plaque and nodule stage that are not located only in hand or trunk, and

the sensitivity of this IHC method is in question in patch stage lesion that are only located in hand or trunk.

# Acknowledgements

Thanks to Dr.Zahra Safai Naraghi for financial support of this study and to undertaker of the archive of Razi Hospital. The authors declare that there is no conflict of interests.

#### References

1. Kaposi M. Idiopathisches Multiple Pigment Sarkom Der Hut. Arch Dermatol Syphiol 1827;(4):265-73.

2. Patel RM, Goldblum JR, Hsi ED. Immunohistochemical detection of human herpes virus-8 latent nuclear antigen-1 is useful in the diagnosis of Kaposi sarcoma. Mod Pathol 2004,17(4):456-60.

3. Pellett PE, Wright DJ, Engels EA, Ablashi DV, Dollard SC, Forghani B, *et al.* Multicenter comparison of serologic assays and estimation of human herpesvirus 8 seroprevalence among US blood donors. Transfusion 2003,43(9):1260-8.

4. Cheuk W, Wong KO, Wong CS, Dinkel JE, Ben-Dor D, Chan JK. Immunostaining for human herpesvirus 8 latent nuclear antigen-1 helps distinguish Kaposi sarcoma from its mimickers. Am J Clin Pathol 2004,121(3):335-42.

5. Schmid H, Zietz C. Human herpesvirus 8 and angiosarcoma: analysis of 40 cases and review of the literature. Pathology 2005,37(4):284-7.

6. Hong A, Davies S, Lee CS. Immun-ohistochemical detection of the human herpes virus 8 (HHV8) latent nuclear antigen-1 in Kaposi's sarcoma. Pathology 2003,35(5):448-50.

7. Uccini S, Scarpino S, Ballarini F, Soriani A, Chilosi M, Montesu MA, *et al*. In situ study of chemokine and chemokine-receptor expression in Kaposi sarcoma. Am J Dermatopathol 2003,25(5):377-83.

8. Serfling U, Lukowsky A, Audring H, Sterry W. Search for Kaposi's sarcoma-associated virus DNA in hemangioproliferative disorders and cutaneous malignant lymphoma. J Cutan Pathol 1997,24(5):298-304.

9. Iscovich J, Boffetta P, Franceschi S, Azizi E, Sarid R. Classic kaposi sarcoma: epidemiology and risk factors. Cancer 2000;88(3):500-17.

10. Antman K, Chang Y. Kaposi's sarcoma. N Engl J Med 2000;342(14):1027-38.

11. Kavak A, Akman RY, Alper M, Buyukbabani N. Penile Kaposi's sarcoma in a human immunodeficiency virus-seronegative patient. Br J Dermatol 2001,144(1): 207-8.

12. Ablashi DV, Chatlynne LG, Whitman JE, Jr., Cesarman E. Spectrum of Kaposi's sarcoma-associated herpesvirus, or human herpesvirus 8, diseases. Clin Microbiol Rev 2002,15(3):439-64.

13. Geraminejad P, Memar O, Aronson I, Rady PL, Hengge U, Tyring SK. Kaposi's sarcoma and other manifestations of human herpesvirus 8. J Am Acad Dermatol 2002,47(5):641-55.

14. Parravicini C, Chandran B, Corbellino M, Berti E, Paulli M, Moore PS, *et al.* Differential viral protein expression in Kaposi's sarcoma-associated herpesvirus-infected diseases: Kaposi's sarcoma, primary effusion lymphoma, and multicentric Castleman's disease. Am J Pathol 2000,156(3):743-9.

15. Tappero JW, Conant MA, Wolfe SF, Berger TG. Kaposi's sarcoma. Epidemiology, pathogenesis, histology, clinical spectrum, staging criteria and therapy. J Am Acad Dermatol 1993,28(3):371-95.

16. Beral V, Peterman TA, Berkelman RL, Jaffe HW. Kaposi's sarcoma among persons with AIDS, a sexually transmitted infection? Lancet 1990;335(8682):123-8.

17. Montagnino G, Bencini PL, Tarantino A, Caputo R, Ponticelli C. Clinical features and course of Kaposi's sarcoma in kidney transplant patients: report of 13 cases. Am J Nephrol 1994;14(2):121-6.

18. Pyo R, Jensen KK, Wiekowski MT, Manfra D, Alcami A, Taubman MB, *et al.* Inhibition of intimal hyperplasia in transgenic mice conditionally expressing the chemokine-binding protein M3. Am J Pathol 2004; 164(6):2289-97.

19. Masini C, Abeni DD, Cattaruzza MS, Capuano

#### 78 Immunohistochemical Detection of the Human Herpes Virus 8 ...

M, Pedicelli C, Cerimele F, *et al.* Antibodies against human herpesvirus 8 in subjects with non-venereal dermatological conditions. Br J Dermatol 2000,143(3):484-90.

20. Lukac DM, Renne R, Kirshner JR, Ganem

D. Reactivation of Kaposi's sarcoma-associated herpesvirus infection from latency by expression of the ORF 50 transactivator, a homolog of the EBV R protein. Virology 1998;252(2):304-12.