# **Case Report**

## Eccrine Porocarcinoma of Scalp: a Rare Case Report

Subrata pal, Jyoti Prakash Phukan, Sanjay Sengupta, Anuradha Sinha

Department of Pathology, Bankura Sammilani Medical College, Bankura, India

#### ABSTRACT

Eccrine porocarcinoma is a rare malignant adnexal tumor of ductal portion of eccrine sweat gland. It occurs commonly in the lower extremities and rarely in scalp, face, ear, trunk and upper extremities. This survey presents a classic case of eccrine porocarcinoma of scalp in a 58 yr old male patient, presenting as cauliflower like growth over parietal aspect of scalp.

Keywords: Eccrine porocarcinomas, Scalp, India

#### Introduction

E ccrine porocarcinoma is a rare malignant adnexal tumor arising from intra-epidermal ductal portion of sweat gland(1). The first case was reported by Pinkus and Mwhregan in 1963 and after that few cases have been documented(2). These rare tumors accountfor 0.005% of all epithelial cutaneous tumors and have been termed as malignant hidroacanthoma simplex, malignant intra epithelial eccrineporoma, eccrine poroepithelioma, malignant syringoacanthoma, dysplastic poroma and sweat gland carcinoma (1-3). It is the malignant counterpart of eccrineporoma, a common benign adnexal tumor. Eccrine porocarcinoma may arise denovo or as a result of malignant transformation of long standing benign counterpart(2). Commonest location of eccrine porocarcinoma is lower extremities. Other uncommon sites are scalp, face & ear, upper extremities, trunk etc(1,2,4). Though uncommon, local recurrence and lymph node metastasis both may occur in eccrine porocarcinoma. Wide excision with negative marginal status is the key management and chemotherapy may be necessary(2,3).

In this case report we are presenting a rare case of eccrine porocarcinomaof scalp in a 58 year old male.

### **Case Report**

A 58 yrold male patient presented with gradually

Received: 12 September 2013 Accepted: 26 March 2014 Address Communications to: Dr.Subrata pal, Department Of Pathology, Bankura Sammilani Medical College, Bankura, India. Email:subratapal1985@gmail.com

increasing painless lobulated exophyticmass at scalp over left parietal region (Fig. 1). It was  $(5 \times 4 \times 4)$  cm in dimension and not fixed with underlying structures. No lymphadenopathy was noted at cervical, pre-auricular and post auricular regions. CT scan of brain did not show any intracranial extension and no calcification was noted in the tumor. All other routine investigations were within normal limit. Wide surgical excision and primary closure of the scalp wound were done. Excised specimen was sent for histopathological evaluation. Multiple sections were examined from the tumor tissue. The sections showed well defined tumor lobules ornests of polygonal to cuboidal cells invading laterally and deep into dermis & subcutaneous tissue (Fig. 2, 3). Individual tumor cell had clear cytoplasm, large pleomorphic and hyper chromatic nuclei with prominent nucleoli. Necrosis and frequent mitosis were also found in the examined sections (Fig. 4). Histopathological examination confirmed the diagnosis of eccrine porocarcinoma. Margins were free from tumor involvement and the lesion involved >7mm deep in dermis. The patient received 6 cycles of chemotherapy and had no recurrence during follow up period of one year.

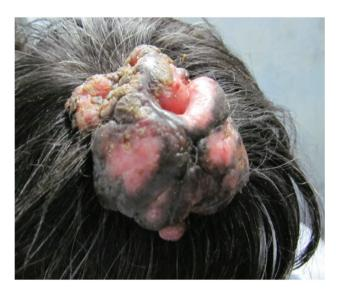

**Fig.1:** Large reddish lobulated exophytic mass over scalp of left parietal region

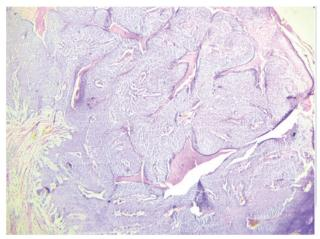

**Fig.2:** Photomicrograph of histopathology of the resected tumor mass shows lobular proliferation of neoplastic cells which invade downwards into dermis and subcutaneous tissue (H& E stain ×40)

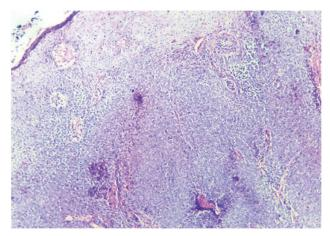

**Fig.3:** Microscopy shows lobules of infiltrating tumor cells in at dermis with marked epidermotropism( H& E stain ×40)

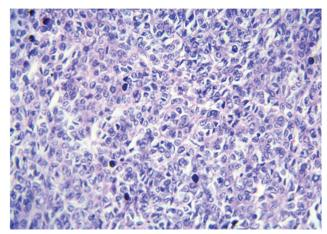

**Fig.4:** Microscopy shows polygonal tumor cells with clear cytoplasm, large hyperchromatic nuclei and prominent nucleoli and frequent mitotic figure (H & E stain ×40)

#### Discussion

Eccrine porocarcinomas, are very rare malignant adnexal tumors arising from intra-epidermal ductal portion of eccrine sweat gland. More than 50% cases involve lower extremities(3). On rare occasion, it may involve head and neck region, upper limbs, trunk and abdomen(1,3). The tumors commonly affect elderly patients of more than 60 years, though cases have been reported in younger age group as well(4). Eccrine porocarcinoma may arise as de-novo or secondary to any preexisting lesions like eccrine poroma, nevus sebaceous, chronic lymphocytic leukemia and actinic keratoses(3,5,6). The commonest presentation is reddish nodular cauliflower like growth or infiltrative vertucous plaque lesion which frequently shows superficial ulceration & bleeding due to trivial trauma(5). In the present case, it was illustrated with a reddish- yellow, lobulated cauliflower like mass without superficial ulceration. Clinically lesions of the extremities should be differentiated from seborrheickeratoses, pyogenic granuloma, amelanotic melanoma, squamous cell carcinoma and basal cell carcinoma and verruca vulgaris(5,7).In their large series, Robson et al. found that specific clinical diagnosis were never correct (7). Clinical features of eccrine porocarcinoma from scalp also mimic cylindroma, eccrine poroma, sebaceous adenoma, sebaceous carcinoma, pilar tumor and metastatic carcinoma(3). In our case it was clinically diagnosed as benign adnexal tumor of scalp.

Searching the English literature revealed thatonly few cases of porocarcinoma are involving scalp (3) which was similar to this survey. But involvement of occipital region was documented by Ritter *et al.*(6). Microscopically eccrine porocarcinoma shows intra-epidermal nests or cords of polygonal anaplastic cells which invade downwards into dermis and subcutaneous tissue. Epidermotropism and ulceration of epidermis are often seen in eccrine porocarcinomas. The tumor cells contain clear cytoplasm, large hyperchromatic nuclei and prominence of nucleoli. Frequent mitosis and necrosis are also seen. Our case showed classical histological features of eccrine porocarcinoma including invasion into dermis, necrosis & increased rate of mitosis. Histopathological differential diagnosis includes metastatic adenocarcinoma, trabecular carcinoma and Merkel cell carcinoma(4). Metastatic adenocarcinomas often exhibit nests of tumor cells in glandular or acinar pattern in epidermis and dermis with hyperplasia of overlying squamous epithelium. Lack of such pattern and absence of any features of primary carcinoma helps to differentiate our case from metastatic adenocarcinoma(8). Trabecular carcinoma and Merkel cell carcinoma exhibit trabecular pattern with classical nuclear features of fine granular chromatin, nuclear moulding, fragmentation and abundant mitosis which were lacking in the present case. Occasionally the neoplastic cells of eccrineporoma may exhibit low grade cytological atypia but the lesions lack infiltrative growth pattern, necrosis and frequent mitosis (7). Cytoplasmof tumor cells in porocarcinoma show PAS reactive, diastase labile glycogen(1). Immunohistochemical features like positivity for CEA, EMA, CK-7 and negative staining for S-100, CK-20 help in diagnosis of difficult cases where histopathological findings are not conclusive(1,3,4).

Treatment of eccrine porocarcinoma is wide local excision with histopathological confirmation of clear margin(1,3,6,7). In case of regional lymph node involvement, lymph node dissection should be considered. In contrast to radiotherapy, chemotherapy is suitable and effective for management of metastatic lesions(1,3).

Regional lymph node metastasis has been reported in 20% cases and local recurrence in 25% cases(2,3,5,9). Distant metastasis is uncommon but reported in previous literatures(9). Prognosis of eccrine porocarcinoma varies on lymph vascular invasion, tumor margin status after resection, mitotic count (>14/HPF), depth of invasion in deeper tissue (>7mm)(7).All of the above features are poor prognostic factors. In our case no nodal metastasis was found and tumor margins were free but depth of the tumor was >7mm and average mitosis was 12/HPF.

Eccrine porocarcinoma of scalp is a rare malignant adnexal neoplasm. Local excision with negative margin is the cornerstone of management. Our case is a classical example of this rare malignancy and emphasizes inclusion of the lesion in the list of differential diagnosis during evaluation of any exophytictumor of scalp.

#### Acknowledgement

The author declares that there is no conflict of interest.

#### References

1. Fung YP. Eccrine Porocarcinoma of the Face. Hong Kong Dermatol Venereoly Bul 1999; 7(2):72-4.

2. Asghar H A, Mahmood H,Faheem M, Rizvi S, Khan KA,Irfan J. Porocarcinoma: A Rare Sweat Gland Malignancy. J Col Phys Surgeon Pak 2009;19(6):389-90.

3. Rana RE, Verma SS, Puri VA, Baliarsing AS. Sweat gland tumour (Eccrine porocarcinoma) of scalp: A rare

tumour. Indian J PlastSurg2005; 38(1):51-3.

4. Chang O, Elnawawi A, Rimpel B, Asarian A and Chaudhry N. Eccrine porocarcinoma of the lower extremity: A case report and review of literature. World J Surg Oncol 2011;9(1):94.

5. E. Vandeweyer, C. Renoirte, S. Musette, A. Gilles. Eccrine porocarcinoma:A Case Report. Acta ChirBelg 2006; 106(1):121-3.

6. Ritter AM, Graham RS, Amaker B, Broaddus WC, Young HF. Intracranial extension of an eccrine porocarcinoma: case report and review of the literature. J Neurosurg1999;90(1):138-40.

7. RobsonA, Greene J, AnsariN, KimB, Seed P T, MckeeP H and Calonge E. Eccrine Porocarcinoma (malignant eccrineporoma): a clinicopathologic study of 69 cases. Am J Surg Pathol 2001; 25(6):710-20.

8. Elder DE, Elenitsas R. Johnson BL Jr, Murphy GF, Xu G. Lever's histopathology of the skin. 10th ed. Philadelphia: Lippincott Williams & Wilkins; 2008

9. Luz Murilo de Almeida, Ogata DC, Montenegro MFG, Biasi LJ, Ribeiro LC. Eccrine Porocarcinoma (Malignant EccrinePoroma): A Series of Eight Challenging Cases. Clinics (Sao Paulo). 2010;65(7):739–42.