Iranian Journal of Pathology | ISSN: 2345-3656

Lymphoepithelial – Like Carcinoma with Papillary Transitional Cell Carcinoma of the Urinary Bladder Associated with Carcinoma in situ Changes of the Urothelium; A Case Report and Review of Literature

Yahya Attaran¹, Simin Moghdam², Ahmad Monabati^{3*}, Reza Sarkeshikian⁴

- 1. M.D, FCAP, Assistant professor of Pathology, Department of Pathology, Shiraz University of Medical Sciences, Shiraz, Iran
- 2. M.D, Department of Pathology, Beheshti Hospital, Shiraz, Iran
- 3. M.D, Professor of Pathology, Department of Pathology and Hematology Research Center, Shiraz University of Medical sciences, Shiraz, Iran
- 4. M.D, Pasteur Pathobiology Laboratory, Shiraz, Iran

KEYWORDS

ABSTRACT

Urinary Bladder like carcinoma, Carcinoma in situ

Article Info

Received 25 Aug 2017; Accepted 28 Feb 2019;

Published Online 10 Jun 2019;

DOI: 10.30699/IJP.14.2.156

Lymphoepithelial - like carcinoma, is rarely recognized in the urinary bladder and less commonly occurs with papillary transitional cell carcinoma i.e. mixed pattern. Also, less uncommon is the occurrence of carcinoma in situ changes in the adjacent urothelium of these tumors. Here, a case of lymphoepithelial – like carcinoma and papillary transitional cell carcinoma associated with carcinoma in situ changes of urothelium of the urinary bladder has been reported the prognosis of this type of malignancy as well as its management will be discussed. Meanwhile, immunohistochemical stains have been carried out to differentiate it from lymphoma of the urinary bladder and the findings will be discussed.

Corresponding Information:

Ahmad Monabati, M.D, Professor of Pathology, Department of Pathology and Hematology Research Center, Shiraz University of Medical sciences, Shiraz, Iran, Email: monabati.am@gmail.com

Copyright © 2019, IRANIAN JOURNAL OF PATHOLOGY. This is an open-access article distributed under the terms of the Creative Commons Attribution-noncommercial 4.0 International License which permits copy and redistribute the material just in noncommercial usages, provided the original work is properly cited.

Introduction

Lymphoepithelioma is a form of undifferentiated carcinoma first described in the nasopharynx, and is more common in young Asian patients (1, 3). Histologically, this type of malignancy is characterized by the syncytial growth of malignant epithelial cells infiltrated by lymphoid cells (1). In this location, this type of malignancy has a close pathogenic link to Epstein – Barr Virus (1).

Lymphoepithelial—like carcinoma with similar histology has been described in a variety of organs including the salivary glands, thymus, lung, skin, stomach, uterine cervix, breast, prostate, and urinary tract (1, 3). Some of these tumors have pathogenic link to EBV-Virus (1, 3). In the urinary tract, though rare, lymphoepithelial like carcinomas are reported in urinary bladder, but isolated cases of this tumor have been reported in

the renal pelvis, ureter and urethra (3). Lymphoepithelial – like carcinoma accompanied by transitional cell carcinoma has been referred to mixed cases (3). Also, more uncommon is mixed cases of Lymphoepithelial - like carcinoma and Transitional cell carcinoma associated with carcinoma in situ of the adjacent urothelium. The most controversial issue is the prognosis and approach to the patient with Lymphoepithelial-Like carcinoma of urinary bladder. It has been suggested that patients with this type of malignancy have more favorable prognosis compared to the conventional invasive urothelial carcinoma as long as it is single (4, 6, 7, 9, 14-16). However, if this type of malignancy is associated with carcinoma in situ, the mode of treatment will be different. Whereas some people believe that more radical approach should be considered (3),

the reason of such aggressive approach will be discussed. Meanwhile, Immunohistochemical stains have been suggested to differentiate this tumor from lymphoma of the urinary bladder (13).

Case Reports

A fifty-eight (58) year-old male came to the hospital with gross and total hematuria since three months prior to admission. Cystoscopy was done, and it revealed a large three (3) cm fungating mass in the right side of the urinary bladder extending to the dome of the bladder. The mass was resected by transurethral resection (TURB) and send for pathology. Past history revealed that he was addicted to opium for many years and he was on Methadone. Routine H&E, PAS\ and imunohistochemical stains for cytokeratins CK7, CK20, P63, Alpha-Methyl –acyl – COA racemase, Thyroid Transcription Factor-1(TTF-1), Epstein –Barr Virus latent Membrane protein (LMP), and CD30 were carried out. Meanwhile, 103 cases of Transitional cell carcinoma (TURB) retrieved from the pathology archive and reviewed while looking for foci of Lymphoepithelial –like carcinoma (LELC), foci of carcinoma in situ changes in adjacent urothelium, muscular invasion and tumor grade. There was no ethical concern about the archives tissues; however, permission was taken to work on the current sample.

Pathological Findings

H&E sections from TUR-B specimen showed foci of syncytial epithelial cells with large hyperchromatic nuclei and a large amount of cytoplasm, sprinkled in between were chronic inflammatory cells mainly lymphocytes, Figure 1 (a & b). In adjacent areas, sections showed papillary transitional cell carcinoma in which the papillary structures were lined by multilayered transitional

cells with large pleomorphic anaplastic nuclei (Figure 1c & d). There was submucosal invasion by highly malignant cells with large pleomorphic nuclei and frequent mitotic figures i.e. high grade (grade III), focally invaded muscular layer (Figure 1e & f) and (Figure 2a, b, & c). H&E sections from another focus showed carcinoma in situ in the urothelium, in which the thickness of transitional epithelium was normal, the individual cells were malignant, and had lost their polarity through the entire thickness of epithelium. The basement membrane was intact (Figure 2a, b) (Figure 2c). In another focus, the same histological features and possible micro-invasion by carcinoma in situ was edematous with submucosa, chronic inflammation and dilated congested vessels (Figure 2a, b & c), (Figure 3a, b, c, d, & f). Immunohistochemical staining of sections showed intense cytoplasmic positivity for CK 7 (Figure 3, a) and focal positivity for CK 20 indicative of dysplastic change according to P. Hardan et al (12) (Figure 3b). Epstein-Barr virus latent membrane-1 (LMP) stain was negative for EBV (Figure 3c, d), while immune staining for P63 revealed intense and diffuse nuclear staining in the transitional as well as syncytial epithelial cells in LELC (Figure 3e).

Also, pathological findings and slides from 103 more cases of transitional cell carcinoma were retrieved from pathology archive and reviewed for the above mentioned changes (table 1).

Clinicopathological features of 103 cases of TCC looking for foci of Lymphoepithelial – like carcinoma, grading, muscular invasion, and carcinoma in situ in urothelium (table 1).

Clinicopathological findings

Clinicopathological features of cases of Lymphoepithelial–Like Carcinoma of the urinary bladder reported in the most relevant English Medical Literatures were reviewed (table 2)

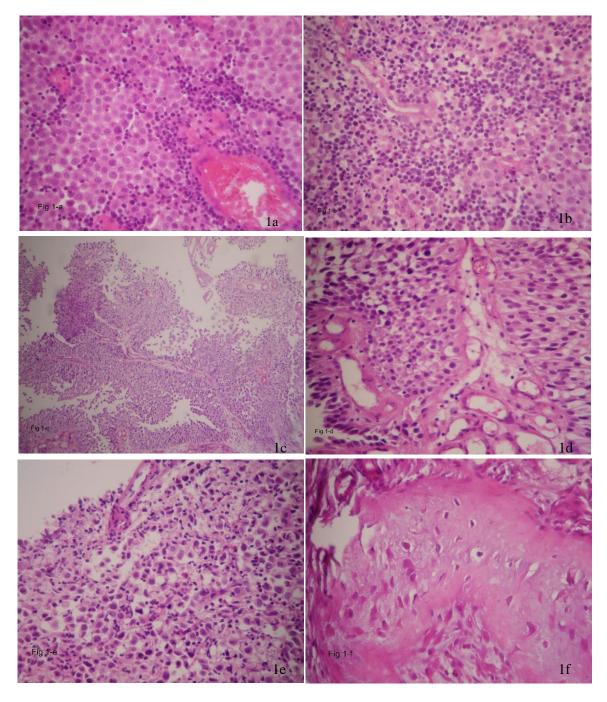

Figure 1. a & b) Show sheaths of syncitial epithelial cells between which are sprinkled lymphoid cells mainly lymphocytes (H&E, 25X). c & d) Photomicrographs show papillary transitional cell carcinoma with several papillary structures lined by larges of transitional cells (H&E, 4X). d) Higher power (H&E, 40x). e) Shows submucosal invasion by malignant cells having anaplastic nuclei and frequent mitosis (H&E, 40X). f) Shows muscular invasion by highly malignant cells (H&E, 40X).

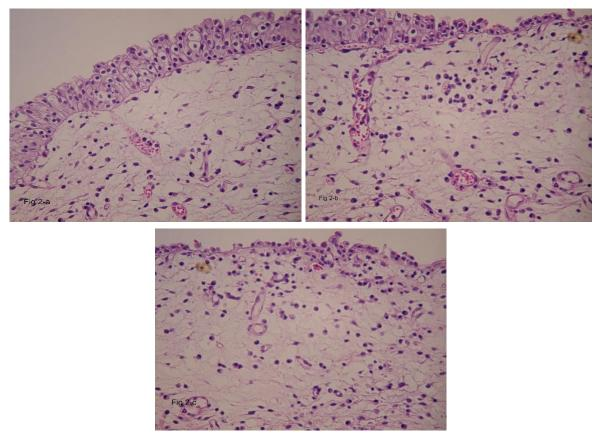

Figure 2. a, b, & c), Photomicrographs show carcinoma in situ changes of urothelium without papillary formation and multi-layering proliferation of malignant transitional cells, the individual cell shows nuclear anaplasia, loss of their polarity through the entire mucosal thickness, the submucosa is edematous, with dilated congested vessels and chronic inflammation (a & b H&E, 25X), c) Shows the same histological features and possible micro invasion by carcinoma in situ (arrows) (H&E, 25X).

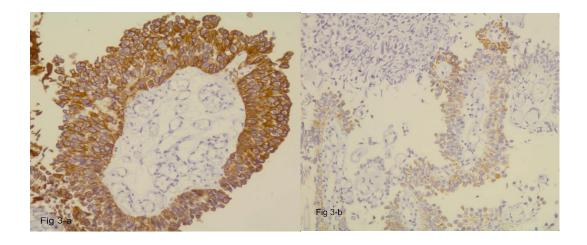

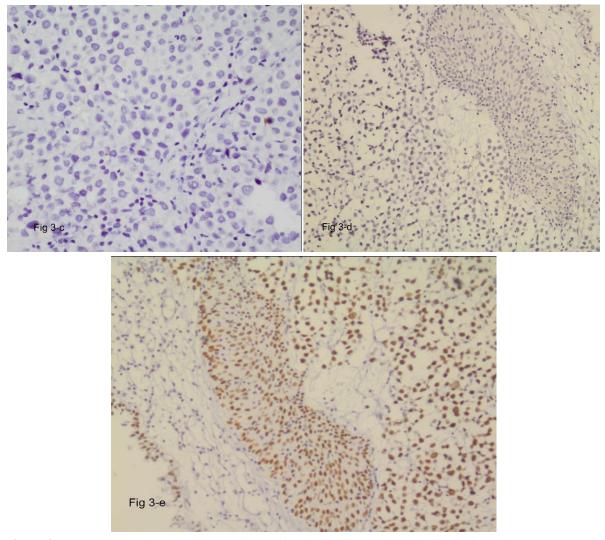

Figure 3. a ,b ,c ,d,& e), immunohistochemical stains show a) Intense cytoplamic staining with CK 7 (25X), b) Focal positivity with CK 20 of transitional cells indicative of dysplastic changes (10X), negative staining with LMP for EBV (c & d, 25X) and diffuse, intensely nuclear staining for P 63 in both Transitional and syncytial epithelial cells (e, 10X).

Table 1. Clinicopathological features of 103 cases of TCC reviewed looking for carcinoma in situ, garde, muscular invasion, and focus of LELC

Grade	Age(mean)	CIS	CIS(Pagetoid)	MuscleInvation	Number	LELC
I	55.3	5	-	-	35 33.9	-
II	66.3	10	-	24/1	4344.7%	-
III	70.6	20	5 48%	8	25 24.2%	1
Total	64.2	35	5	10	103	1

Table 2. Continued, Clinicopathologic features of the Lymphoepithelial like carcinoma of G. U. Tract reported in world Medical Literatures

Ref. No	No. of Cases	Author's Name	Gender & Age Range	Pattern of tumor	Recommendation of therapy
4	-	Mahul B. Amin	-	Comments on diagnostic, therapeutic and prognostic implications	Pure & Predominant LELC have favorable Prognosis, Focal LELC should be treated with more aggressive procedure
5	13	Lopes-Beltran et al	M=9 F=4 67-82	Focal=4 Pure =3 Predominant =6	Favorable prognosis in pure and predominant form cases multi-agents chemotherapy recommended for salvage of bladder function
16	1	N.M. Pantelides et al	64 year Male	Focal Dis. More aggressive Diffuse and pure or predominant tumor are less aggressive	Focal radical cystectomy, pure & predominant are less aggressive -bladder preserved, all patients treated with TUR-B & chemotherapy
9	1	Antonio B. Procaro et al	72-year old , male	Pure & Predominant has favorable Prognosis , Focal LELC has poor prognosis	Pure & Ptedominent should be treated with TUR-B & Chemotherapy to salvage bladder, patient with focal Dis. Should be treated with radical cystectomy and systemic therapy
7	11	Amin MB. et al	52-79	3 pure 8Mixed with LELC and TCC FOCAL (3/8)	Chemotherapy and TUR-B Potential of salvaging Bladder function
8	30	E.F. Tamas et .al	Mean age 67.6 years 21 males (70 %)	Seventeen cases pure 56.7 % 13 cases were mixed, 47 % with TCC	Partial cystectomy would be ill advised
14	1	E. R. Kessler et al	65Year- old , female	Pure LELC more responsive to chemotherapy	Pure type of LELC more responsive to chemotherapy

Discussion

Lymphoepithelial carcinoma is considered to be an undifferentiated carcinoma of the nasopharynx described first at this location, and has bimodal age-incidence (1). Cases have shown to have familial aggregation, genetic predisposition, environmental factor influence and pathogenic link to Epstein –Barr virus (EBV). It has been proposed that this tumor requires EBV genome expression for initiation while the maintenance and progression requires alteration in the cellular genes (1). The treatment of choice for this type of malignancy is a combination of radiation and chemotherapy with 83% 10-year survival (1). Lymphorpithelial—like carcinoma has been described in many organs including the salivary

glands, thymus, lung, skin, esophagus, stomach, liver, gall bladder, G.U. tract, uterine cervix and prostate (1), most of which have close pathogenic link with EBV (1). In the salivary glands, lymphoepithelial-like carcinoma has considered to be a subtype of undifferentiated carcinoma with evidence of familial clustering, which is more frequent among Eskimos and Chinese and has close pathogenic and serologic links with EBV infection, and the overall outcome and prognosis is clearly better than undifferentiated carcinoma(1). In the thymus, lymphoepitheliallike carcinoma has been described and the documentation of EBV genome in some cases suggested that the similarity with nasopharyngeal carcinoma extends beyond the morphological parameters (1). In the lung, lymphoepithelial-like carcinoma is considered to be a subtype of large cell undifferentiated carcinoma and EBV genome has been documented. This tumor is more frequent in Orientals, and the prognosis is better than nonsmall cell undifferentiated carcinoma of the equivalent stage (1).In the stomach. lymphoepithelial-like carcinoma has been described with strong pathogenic relation to EBV. The EBV expression makes the prognosis better, which is possibly related to the presence of activated cytotoxic T-cell infiltrate (1). In the prostate, it has been described and considered to be a variant of adenocarcinoma (1). In the G.U. tract, Lymphoepithelial-like carcinoma has been seen most commonly in the urinary bladder, but cases have been also reported in renal pelvis, as well as the ureter and urethra. The first report of this carcinoma of the urinary bladder was described by L.R. Zukerberg et al in 1991 (13). In the urinary bladder and renal pelvis, as most authors suggested, Lymphoepithelial-like carcinoma has pathogenic link to EBV (1).

The most controversial issue is the approach to and the management of the patient with lymphoepithelial-like carcinoma of urinary bladder. E.F. Tamas et al reported 30 cases of lymphoepithelial-like carcinoma of urinary bladder, renal pelvis and urethra. They divided their cases into pure and mixed cases (with conventional TCC) and found an association of urothelial carcinoma in 47 % and also possibility

for multifocality. Accordingly, the partial cystectomy would be typically ill advised for lymphoepithelial—like carcinoma (3) because of chance of multifocality.

On the other hand, some authors believe that the tumor of lymphoepithelial-like carcinoma has a favorable prognosis compared more conventional urothelial carcinoma, the 5-year actuarial survival for lymphoepithelial-like carcinoma is 59 % (3). Still, others believe that because lymphoepithelial-like carcinoma is more systemic chemotherapy sensitive radiotherapy, as has been suggested by Tateki Yoshino et al (8), TUR-B alone or combined with adjuvant systemic chemotherapy for pure or predominant mixed pattern, as has been suggested by Antonio B. Porcaro et al , and FM Izquierdo – Garcia et al (15,&9) is recommended. They claim that because the prognosis was very good after radiotherapy and chemotherapy, preserving the bladder despite of the muscle infiltration should be considered (15). N.M. Pantelides et al suggested that there is a growing evidence for the efficiency of chemotherapy coupled with TUR-B as part of a bladder-preserving treatment option (16). Sten Holmang et al. believed that diffusely pure or predominant lymphoepithelial-like carcinoma had good prognosis and when treated with locoregional therapy there was no evidence of disease for 4 while the patient with years, focal Lymphoepithelial-like carcinoma had a poor similar to conventional prognosis bladder carcinoma of the same size and stage. In these cases, radical cystectomy and systemic chemotherapy are recommended (15). Meanwhile, S. Willamson et al recommended TUR-B with systemic chemotherapy, however; a large-scale study with long term follow-up is recommended (6). In an attempt to try to solve the controversial problem of approach and treatment of the patient with lymphoepithelial-like carcinoma, histologic parameters are the main determinants in the prognosis of this type of malignancy i.e. whether the tumor is pure or and diffuse, has a mixed pattern, focality and/or is associated with carcinoma in situ changes, since carcinoma in situ changes (as seen in six out of 30 cases) has a tendency for multifocality (3). Antonio Lopez – Beltran et al reported 14 % carcinoma in situ in the adjacent urothelium and muscular invasion in 13 cases (5), and Kakizo et al examined cystectomy specimens from 118 cases of Transitional cell carcinoma and they found carcinoma in situ and dysplasia adjacent to and remote from the visible tumor. They found that more than 50% of grade III transitional cell carcinoma were associated with carcinoma in situ and dysplasia in adjacent and remote from visible tumor (11).

In conclusion, thorough pathologic examination is very important in the prognosis and therapy decision of these patients. By considering the chance of multifocality and also the association with carcinoma in situ, we propose to take multiple biopsies from the mass, adjacent urothelium, and random biopsies from normal looking urothelium to rule out concurrent carcinoma in situ or dysplasia, before proceeding and choosing a definite procedure. This is helpful to see whether the lymphoepithelial—like carcinoma is focal or

diffuse, pure or mixed, associated with carcinoma in situ or dysplasia. In case of single pure lymphoepithelial-like carcinoma, prognosis is excellent and therapeutic maneuvers are more bladder saving. In the case of multifocality and association with carcinoma in situ, a more radical approach is recommended. In this regard, immunohistochemical stain for CK 20 is recommended by P. Hardan et al (12), before a definite procedure is being determined, whether it is radical cystectomy, partial cystectomy, or TUR-B and systemic chemotherapy.

Acknowledgements

The authors would like to thank Miss S. Sayahi for her secretarial assistance.

Conflict of Interest

The authors declare that there is no conflict of interest regarding the publication of this article.

References

- Amin MB, Histological variants of urothelial carcinoma: diagnostic, therapeutic and prognostic implications. Modern Pathology. (2009)22 , 96 - 118. https://doi.org/10.1038/modpathol.2009.26
- Amin MB, Ro JY, Lee KM, Ordóñez NG, Dinney CP, Gulley ML, et al , Lymphoepithelial – Like carcinoma of the urinary bladder Am J Surg Pathol. 1994; (5): 466-473 . https://doi.org/10.1097/00000478-199405000-00005
- Beltrán AL, Luque RJ, Vicioso L, Anglada F, Requena MJ, Quintero A, et al. Lymphoepithelioma-like carcinoma of the urinary bladder: a clinicopathologic study of 13 cases, Virchows Archiv. 2001; 438: 552-557

https://doi.org/10.1007/s004280000378

- Hardan P, Eardly I, Joyce AD, Cytokeratin 20 as an objective marker of urothelial dysplasia, British Journal of Urology International.1996; 78: 870 -875. https://doi.org/10.1046/j.1464-410X.1996.23511.x
- HOLMANG S, BORGHEDE G, Johansson SL. Bladder carcinoma with lymphoepithelioma-like differentiation: a report of 9 cases. The Journal of urology. 1998
 Mar;159(3):779-82. https://doi.org/10.1016/S0022-5347(01)63727-3
- Izquierdo-Garcia FM, Garcia-Diez F, Fernandez I, Perez-Rosado A, Saez A, Suarez-Vilela D, et al. Lymphoepithelial – Like carcinoma of the urinary bladder three cases with clinicopathological and P 53

- Protein expression study , Virchows Archiv. 2004; 444 : 420-425 . https://doi.org/10.1007/s00428-004-1000-x
- Kakizoe T, Matumoto K, Nishio Y, Ohtani M, Kishi K, Significance of carcinoma in situ and dysplasia in association with bladder cancer, The Journal of Urology. 1985; 133 (3): 395 – 398. https://doi.org/10.1016/S0022-5347(17)48994-4
- Kessler ER, Amini A, Wilson SS, Breaker K, Raben D, La Rosa FG, et al. Lymphoepithelioma – Like carcinoma of the urinary bladder, Oncology Journal , Bladder Cancer. June 15, 2015.
- 9. Mills SE, Greenson JK, Hornick JL, Longacre TA, Reuter VE Sternberg's Diagnostic Surgical Pathology, 6th Edition, Wolters Kluwer Health, page 960 and 1183.
- Pantelides NM, Ivaz SL, Falconer A, Hazell A, Winkler M, Hrouda D, et al. Lymphoepithelial Like carcinoma of the urinary bladder: A case report and review of systemic treatment options, Urology Annals. 2012; (4)45-47

 https://doi.org/10.4103/0974-7796.91626
- 11. Porcaro AB, Gilioli E, Migliorini F, Antoniolli SZ, Iannucci A, Comunale L, Primary lymphoepithelial Like carcinoma of the urinary bladder report of one case with review and update of literature after a pooled analysis of 43 cases , International Urology and Nephrology. 2003; 35 : 99-106. https://doi.org/10.1023/A:1025981106561
- 12. Rosai J Rosai and Ackerman's surgical pathology, 10ed. New York: Elsevier; pages 297, 373, 599, 632, 636, 837,

- 951, 1205, 373, 599, 632, 636, 837, 951, 1205, 1296 and 1303.
- Stein JP, Lieskovsky G, Cote R, Groshen S, Feng AC, Boyd S, et al. Radical Cystectomy in the Treatment of Invasive Bladder Cancer: Long-Term Result in 1,054 patients, Journal of Clinical Oncology. 2001; 19(3): 666-675
 - https://doi.org/10.1200/JCO.2001.19.3.666
- 14. Tamas EF, Nielsen ME, Schoenberg MP, Epstein JI. Lymphoepithelioma-like carcinoma of the urinary tract: a clinicopathological study of 30 pure and mixed cases. Modern pathology. 2007 Aug; 20(8): 828. https://doi.org/10.1038/modpathol.3800823
- 15. Williamson SR, Zhang S, Lopez-Beltran A, Shah RB, Montironi R, Tan PH, et al. Lymphoepithelioma-like

- carcinoma of the urinary bladder: clinicopathologic, immunohistochemical, and molecular features. The American journal of surgical pathology. 2011 Apr 1;35(4):474-83.
- https://doi.org/10.1097/PAS.0b013e31820f709e
- Yoshino T, Ohara S, Moriyama H. Lymphoepitheliomalike carcinoma of the urinary bladder: a case report and review of the literature. BMC research notes. 2014 Dec;7(1):779. https://doi.org/10.1186/1756-0500-7-779
- 17. Zukerberg LR, Harris NL, Young RH. Carcinomas of the urinary bladder simulating malignant lymphoma. A report of five cases. The American journal of surgical pathology. 1991 Jun;15(6):569-76. https://doi.org/10.1097/00000478-199106000-00005

How to Cite This Article:

Attaran Y, Moghdam S, Monabati A, Sarkeshikian R. Lymphoepithelial – Like Carcinoma with Papillary Transitional Cell Carcinoma of the Urinary Bladder Associated with Carcinoma in situ Changes of the Urothelium; A Case Report and Review of Literature. Iranian Journal of Pathology. 2019; 14(2): 156-64.