Iranian Journal of Pathology | ISSN: 2345-3656

Sclerosing Stromal Tumor: A Rare Ovarian Neoplasm

Shilpa Bairwa*, Rahul Narayan Satarkar, Shivani Kalhan, Shilpa Garg, Ashok Sangwaiya, Pawan Singh

Dept of Pathology, SHKM, GMC, Nalhar, Mewat, Haryana, India

| KEYWORDS | ABSTRACT |
|--|---|
| Benign ovarian neoplasm Pseudolobular pattern Sclerosing stromal tumor | Ovarian sex cord-stromal tumors are relatively infrequent neoplasms that account for approximately 8% of all primary ovarian neoplasm. Sex cord-stromal tumors of the ovary include granulosa cell tumors, fibrothecomas, Sertoli-Leydigcell tumors, steroid cell tumors, and sclerosing stromal tumors (SST). Sclerosing stromal tumors account for 2% to 6% of ovarian stromal tumors. Despite the rarity of this particular neoplasm, it is not always possible to predict the presence of this tumor preoperatively on the basis of clinical and sonographic findings. Histopathological and immunohistochemical (IHC) examinations confirm the diagnosis. Herein, the clinical findings and histopathological features of SST are described in a 24-year-old |
| Article Info | |
| Received 14 May 2016; Accepted 02 Jul 2017; | |
| Published Online 2017; | female. |

Corresponding Information: Dr. Shilpa Bairwa, Department of pathology, SHKM, GMC, Nalhar, Mewat, Haryana, India, Email: dr.shilpabairwa16@gmail.com

Copyright © 2017, IRANIAN JOURNAL OF PATHOLOGY. This is an open-access article distributed under the terms of the Creative Commons Attributionnoncommercial 4.0 International License which permits copy and redistribute the material just in noncommercial usages, provided the original work is properly cited.

Introduction

Sclerosing stromal tumor (SST) is an extremely rare benign ovarian neoplasm. It is a subtype of ovarian stromal neoplasm of sex chord-stromal origin that has distinctive clinical and pathological features, which differ from those of other stromal tumors (1). SST accounts for 2% to 6% of ovarian stromal tumors. These tumors occur predominantly in the second and third decade of life(2). Patients usually present with menstrual irregularities, pelvic pain, and an abdominal mass. SSTs are mostly hormonally inactive. If hormonally active, they are usually androgenic and occur most frequently during pregnancy(3). Fewer than 208 cases withSSTs are described in the literature since its first description in 1973 by Chalvardijan and Scully, indicating the rarity of this entity(4).

Histopathological and immunohistochemical (IHC) examinations confirm the diagnosis. Herein, the clinical findings and histopathological features of SST are described in a 24-year-old female.

Casereport

A 24-year-old mother presented with menstrual irregularities and dull aching lower abdominal pain. On physical examination, a firm mass in the hypogastric region was noted. Pelvic ultrasonography showed a right adnexal, solid cystic mass measuring 9.5x8.5 cm with normal left ovary, uterus and endometrium. All laboratory investigations including tumor markers and serum hormonal assays were within normal limits. Unilateral salpingo-oophorectomywas conductedand biopsies from the omentum, peritoneum, and left ovary were taken.

The gross examination of the resected specimen showed an encapsulated, globular mass measuring 10x10x8 cm with an elongated fallopian tube measuring 7.5 cm in length. The external surface was smooth and intact. Cut surface was grey white to yellowish, solid with a rubbery consistency and small cystic spaces (Figure 1).

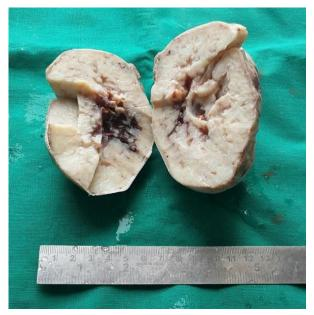

Figure 1. Photograph of encapsulated, globular mass with grey white to yellowish, solid cut surface

No hemorrhage or necrosis was noted. Light microscopic examination revealed a well-

Light microscopic examination revealed a wellencapsulated tumor with a pseudo-lobular pattern (Figure 2).

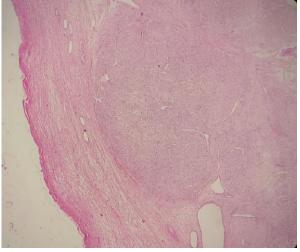

Figure 2. Photomicrograph of a well-encapsulated tumor with a pseudo-lobular pattern (H&E staining, 100X)

The cellular areas were separated by edematous, collagenous, and hypocellular areas (Figure 3).

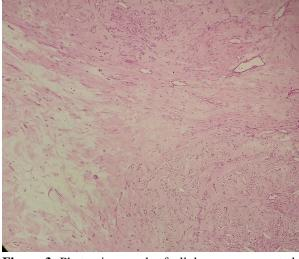

Figure 3. Photomicrograph of cellular areas separated by edematous, collagenous, and hypocellular areas(H&E staining, 200X)

There were two cell types within the lobules; spindle cells producing collagen and polygonal cells with round to oval nuclei, fine chromatin and prominent nucleoli. Many thin-walled blood vessels, some with branching, simulating a hemangiopericytomatous pattern were also observed in the cellular areas (Figure 4).

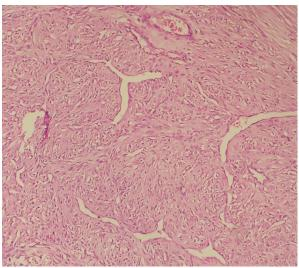

Figure 4. Photomicrograph of two cell types, spindle and
polygonal, with hemangiopericytomablood
vessels(H&E staining, 400X)

Normal ovarian stroma was not identified in any sections. No mitotic activity was noted.

Based on the above clinical and histopathological findings, a diagnosis of SST was established.

Discussion

Ovarian sex cord-stromal tumors are relatively infrequent neoplasms that account for approximately 8% of all primary ovarian neoplasms(5). Sex cord-stromal tumors of the include granulosa ovary cell tumors. fibrothecomas, Sertoli-Leydig cell tumors, steroid cell tumors, and SSTs (6). SSTs account for only 6% of sex cord-stromal tumors (2).

The most common clinical symptoms include menstrual irregularities, pelvic pain, and nonspecific symptoms related to an ovarian mass(1). Masculinization or anovulation may be present in some patients, as they are occasionally associated with estrogen and androgen secretion(3). SSTs usually present in the 2nd and 3rd decades of life; whereas, other ovarian stromal tumors present in the 5th or 6th decade of life(1).

The etiology of SSTs is not well understood. Ismail et al., proposed the hypothesis that an endocrine milieu might be responsible for the morphology of SSTs and that they may develop from pre-existing ovarian fibromas(7). Damajanov et al., on the basis of ultrastructural features, postulated that SSTs are derived from the pluripotent immature stromal cells of the ovarian cortex(8). However, it is proposed that SSTs are derived from a population of muscle specific actin positive elements from the theca externa, namely, the perifollicular myoid stromal cells. Tiltman and Haffeyee suggested that SSTs and thecoma are probably closely related entities as they share some morphological features and antigenic determinants such assmooth muscle actin and vimentin(9).

Histologically, it is characterized by a pseudolobular arrangement with cellular areas and hypocellular interlobular areas. Cellular areas consist of a dual population of cells comprising of spindled fibroblastic cells and round to oval to polygonal lipid containing cells(4). In some cases, clear cells show signet ring cell morphology. Such cases require differentiation from the Krukenberg tumor. However, they can be differentiated as the latter are mostly bilateral and usually occur in the 6thand 7thdecades of life and lack a pseudo-lobular pattern. The Krukenberg tumor also exhibits mitotic activity and nuclear atypia(2). Cellular areas also show many thin-walled blood vessels mimicking vascular tumors, but inhibin positivity suggests the diagnosis of SSTs(10).

The other main differential diagnoses of SSTs include other sex cord-stromal tumors such as fibroma and thecoma. Sex cord-stromal tumors can be differentiated from SSTs, based on different histopathological findings(4).

Massive ovarian edema might be confused with SSTs. However, this confusion can be resolved by finding the entrapped ovarian tissue within the edematous stroma in massive ovarian edema(11).

On IHC, SSTs show positivity for vimentin, smooth muscle actin, alpha inhibin, calretinin, estrogen receptor (ER) ER, progesterone receptor (PR) PR, and vascular endothelial growth factor (VEGF). They are negative for S100 and epithelial markers(9).

SSTs can be treated successfully by enucleation or unilateral salpingo-oophorectomy. No local or distant recurrences are reported in the literature(12).

Conclusion

Due to the rarity of SSTs, it is not always possible to predict the presence of this tumor preoperatively on the basis of clinical and sonographic findings. SSTs should be considered in young females with unilateral, solid cystic, complex ovarian mass and related symptoms. It has a benign course and entails a very good prognosis with conservative surgical treatment. Characteristic histopathological features and IHC establish the diagnosis.

References

1. Fotedar V, Gupta MK, Seam RK, Tiwari A. Sclerosing stromal tumor of ovary. South Afr J Gynaecol Oncol 2012;24(2):66-8.

2. Peng HH, Chang TC, Hsueh S. Sclerosing stromal tumor of ovary. Med J 2003;26:444-8.

3. Cashell AW, Cohen ML. Masculinizing sclerosing stromal tumor of the ovary during pregnancy. Gynecol Oncol 1991;43:281-5.

4. Ozdemir O, Sari ME, Sen E, Kurt A, Ileri AB, Atalay CR. Sclerosing stromal tumor of ovary. A case report and the review of literature. Niger Med J 2104;55:432-7.

5. Young RH. Sex cord-stromal tumors of the ovary and testis: their similarities and the differences with consideration of selected problems. Mod Pathol 2005;18:59-62.

6. Chang CM, Shin SL. Sclerosing stromal tumor of the ovary in a three-year-old girl. J I Radiol Sci 2011;36:59-62.

7. Ismail SM, Walker SM. Bilateral virilizing sclerosing stromal tumors of the ovary in a pregnant woman with Gorlin's syndrome: implications for pathogenesis of ovarian stromal neoplasms. Histopatholgy 1990;17:159-63.

8. Damajnov I, Drobnjak P, Grizelj V, Longhino N. Sclerosing stromal tumors of the

ovary: a hormonal and ultrastructural analysis. Obstet Gynecol 1975;45:675-9.

9. Tiltman AJ, Haffajee Z. Sclerosing stromal tumors of the ovary, thecomas and fibromas of the ovary: an immunohistochemical profile. Int J Gynecol Pathol 1999;18:254-8.

10. Kaygusuz EI, Cesur S, Centiner H, Yavuz H, Koc N. Sclerosing stromal tumor in young women: Clinicopathologic and immunohistochemical spectrum. J Clin Diagn Res 2013;7:1932-5.

11. Ihara N, Togashi K, Todo G, Nakai A, Kojima N, Ishigaki T, Suginami N, Kinoshita M. Sclerosing stomal tumor of the ovary: MRI. J Comput Assist Tomogr 1999;23:555-7.

12. Hafez AAE. Sclerosing stomal tumor of the ovary: A rare entity with distinctive features. Case Reports in Clinical Pathology 2014;1:5-7.

How to Cite This Article:

BAIRWA, S., Satarkar, R., Kalhan, S., Garg, S., Sangwaiya, A., Singh, P. Sclerosing Stromal Tumor: A Rare Ovarian Neoplasm. Iran J Pathol, 2017; 12(4): 392-395.