

## Assessment of Neutrophil Extracellular Traps (NETs) and Macrophage Ratio in the Inner and Outer Area of Carotid Artery Stenosis

Shirin Saberianpour<sup>ID</sup>, Mohammad Hadi Saeed Modaghegh<sup>ID</sup>, Mohammad Mahdi Kamyar\*<sup>ID</sup>

Vascular and Endovascular Surgery Research Center, Mashhad University of Medical Sciences, Mashhad, Iran

### KEYWORDS

Arteries, NETs, Macrophage, Plaque

Scan to discover online



**Main Subjects:**  
Cardiovascular Pathology

Received 14 Sep 2021;

Accepted 21 Aug 2022;

Published Online 28 Aug 2022;

[10.30699/ijp.2022.538238.2713](https://doi.org/10.30699/ijp.2022.538238.2713)

### ABSTRACT

**Background & Objective:** It is noteworthy that vast data links NETs to human arterial thrombosis. In the current study, extracellular neutrophil networks and macrophage polarization were assessed in the area outside and inside the Carotid artery stenosis.

**Methods:** The sample of Carotid plaque of the patient was divided into two halves with a transverse incision; the terms inner part and outer part were used for the plaque's inner part and the adjacent area. Samples were sorted in 10% formalin for CD163, CD11c, MPO, and histone H3 immunohistochemistry assessment, while part of the sample was stored at -80°C for western blotting assay with PDA4 marker.

**Results:** Results of this study showed that the extracellular neutrophil in the inner part of the Carotid plaque was significantly increased ( $P < 0.0001$ ), while the number of M1 and M2 macrophages was higher in the inner part compared with the outer part of the Carotid plaque ( $P < 0.0001$ ).

**Conclusion:** The distribution of NETs and the ratio of macrophages differ in the arterial plaque's inner and outer parts.

### Corresponding Information:

**Mohammad Mahdi Kamyar**, Vascular and Endovascular Surgery Research Center, Mashhad University of Medical Sciences, Mashhad, Iran Email: [Kamyarmm@mums.ac.ir](mailto:Kamyarmm@mums.ac.ir)

Copyright © 2022. This is an open-access article distributed under the terms of the Creative Commons Attribution- 4.0 International License which permits Share, copy and redistribution of the material in any medium or format or adapt, remix, transform, and build upon the material for any purpose, even commercially.

### Introduction

Occlusion of the arteries artery is a disease that involves the development of plaque in the arteries. These plaques consist of fibrous tissue, cholesterol, calcium, and cell debris adhering to the artery wall (1). These plaques are known as atherosclerosis. Such plaques allow blood entrance to the brain, causing a disorder. Due to potential brain damage, arteries artery occlusion is considered a serious disease. The findings of the previous studies suggest that NETs (Neutrophil extracellular traps) are important and significantly influence the development and progression of atherosclerotic plaques (2). In addition, NETs may induce and lead to arterial thrombus formation, stability, and expansion. Neutrophils, macrophages, and less importantly, eosinophils and mast cells produced ETs (Extracellular traps) following the onset of the complications of coronary plaques (3). In turn, ETs formation spans all the steps of the evolution of coronary thrombosis. Various leucocyte types and their ETs are involved in orchestrating the organization and maturation of the thrombus towards stability time-dependently (4).

More knowledge regarding ETs' roles in athero-thrombotic disease is crucial since it can provide novel strategies to treat cardiovascular diseases. In the case of totally maximum intima-media thicknesses of the internal arteries, heterogeneous plaques were shown to be associated with the risk of lacunar infarction, stroke,

cardiovascular disease, and coronary artery disease (5). The morphology of artery plaques and the internal arteries stenosis degree are mutually dependent factors, showing the severity of the atherosclerotic disease. The immune cells show a higher inflammatory status in the arteries plaque compared to similar cells of the peripheral blood circulation (6). The expression of both anti-inflammatory and pro-thrombotic/proinflammatory mediators are altered in the plaque's milieu suggesting the significant role of balance between these mediators in the progression of artery disease (7). Elevated macrophage density in the atherosclerotic plaques of arteries was associated with plaque, lipid content, and elevated plasma levels of low-density lipoprotein cholesterol. Studies revealed that the atherosclerotic plaque's M1 macrophage content is associated with elevated inflammation or fibrinolysis and the incidence of clinical ischemic stroke (8). The production of NETs was first described as an unrecognized neutrophils' defense mechanism since it was able to entrap and probably eliminate a wide variety of pathogens (8, 9). Yet, mounting evidence demonstrated that NETs are involved in various pathophysiological conditions. NETs were shown to be present in the atherosclerotic plaques of humans and animal models and are engaged in various mechanisms leading to atherogenesis (10). NETs are among the factors that induce oxidative stress

and oxidize high-density lipoprotein particles, thus decreasing their favorable capacity for cholesterol efflux. Also, NETs induce the dysfunction and apoptosis of endothelial cells and enhance the production of anti-DNA autoantibodies (11, 12). Besides, NETs enhance the pro-thrombotic molecules accumulation, including fibrinogen and von Willebrand factor, thus significantly leading to thrombus formation. It is noteworthy that vast data links NETs to arterial and venous thrombosis in animal models and humans (13). In the current study, extracellular neutrophil networks and macrophage polarization were assessed in the area outside and inside the Carotid plaque.

## Material and Methods

### Sample Collection

The case study was performed with the approval of the Medical Ethics Committee of Mashhad University of Medical Sciences. According to the symptoms of the disease and diagnostic tests such as angiography, the patient referred to the hospital has been reported to have carotid plaque. Confirmed case of carotid plaque was selected to participate. Samples of Carotid plaque of the patient were divided into two halves; the inner part of the plaque is the part adjacent to the vessel's lumen, and the outer part is attached to the wall of the vessel. The selected patient in this study had no inflammatory or autoimmune diseases and did not take any immunosuppressive drugs. Carotid plaque was excised, and half of them were stored in 10% formalin, while the other halves were stored at -80°C for molecular studies.

### Immunohistochemically Studies

The immunohistochemistry assay of CD163, CD113, MPO, and Histone H3 marker was done on two groups consisting of both inner and outer parts of the Carotid plaque using the Detection Kite. First, the excised tissues were put in the tissue processor device (Tissue processor, POOYAN model: MIK 2230, serial 223073, made in Iran) before undergoing tissue passage. Then, the tissues were infiltrated using liquid paraffin; then, they were formed into blocks. A microtome was used to cut the blocks; the produced sections were put on glass slides. Following the preparation, fixation, and molding of the tissue, the slides of the samples were prepared. Deparaffinized slides were done with added peroxidase inhibitor in the dark for ten minutes to inhibit the endogenous peroxidase. Ten minutes later, the slides were rinsed using PBS buffer three times. Then, the prepared solutions comprised primary antibodies for Mouse anti-human CD163 Monoclonal Antibody (Clone MRQ-26), Anti-CD11c antibody [N418] (ab33483), Anti-Histone H3 antibody (ab18521), Anti-Myeloperoxidase antibody (ab9535), were incubated at room temperature for 2-3 hours. Then, the PBS buffer was rinsed three times. Master Polymer Plus Detection System Peroxidase (100 microliters) was added to any of the samples and then rinsed three times following incubation for 30 minutes at room temperature. The

prepared slides were investigated using a light microscope.

### Investigation of PAD4 Protein Expression using Western Blotting

The PAD4 (Peptidyl arginine deiminase 4) level was measured using western blotting; protein lysate (50 µg) was placed in each lane and electrophoresed in SDS-PAGE (10%) and transferred to the membrane of polyvinylidene di-fluoride (Merck Millipore). A primary antibody was used against PAD4 (Cell Signaling) for the immune reaction. In brief, bovine serum albumin 1% (Sigma) was used to block the membranes for 1 hour; then, the membranes were incubated using the diluted antibody (with 1: 1000 dilution), which contained bovine serum albumin (5% w/v), Tween 20 (0.1%), and 1X Tris-buffered saline, overnight. After rinsing phosphate buffered saline and 0.1% Tween 20 (10 minutes each) three times, the membranes were incubated using HRP-conjugated secondary antibodies (Cat no:7074; Cell Signaling) at RT for 1 hour. Then, the membranes were rinsed three times with phosphate buffered saline. X-ray films and the ECL system (Roche) were used to visualize the immune-reactive bands. Band densities were calculated using ImageJ software (ver. 1.4). This assay was done in triplicate. The relative PAD4 peptide content was expressed after normalization to the GAPDH housekeeping protein (Abcam).

### Statistical Analysis

We used Graph Pad Prism 8 to perform our *statistical* calculations. For statistical analysis, we used independent samples T-test or its non-parametric equivalents. Mann-Whitney U test was used for quantitative variables and Chi-square (or Fisher's exact test) for qualitative variables.

## Results

### Confirmation of Carotid Plaque in Patient

Physical examination and clinical history were the first steps to diagnosing the disease. Carotid plaque can be suspected by listening to the sound of arteries in the neck area with a medical earphone. The presence of sound in this area is one of the characteristics of Carotid stenosis. Next, the patient's physical and mental abilities (such as strength, memory, and speech) should be examined. If carotid stenosis is suspected, the doctor prescribes one of the diagnostic angiographic tests. In [Figure 1](#), contrast injection shows carotid stenosis in angiographic images.

### Increase of M1 and M2 Macrophages in Outer Area compared to Inner Area

The CD163 marker is known as the type 2 macrophage marker. The CD11c marker is the type 1 macrophage ( $P < 0.0001$ ). On the other hand, the ratio of M1 to M2 macrophages in the inner region increased from 0.2 to 0.3. In contrast, the ratio of M2 to M1 macrophages decreased from 5 in the inner region to 3.3 in the outer region ([Figure 2](#) and [Figure 3](#)).



**Fig. 1.** The angiographic image of the patient with Carotid Artery Stenosis; Carotid plaque is located between the internal carotid artery and common carotid artery

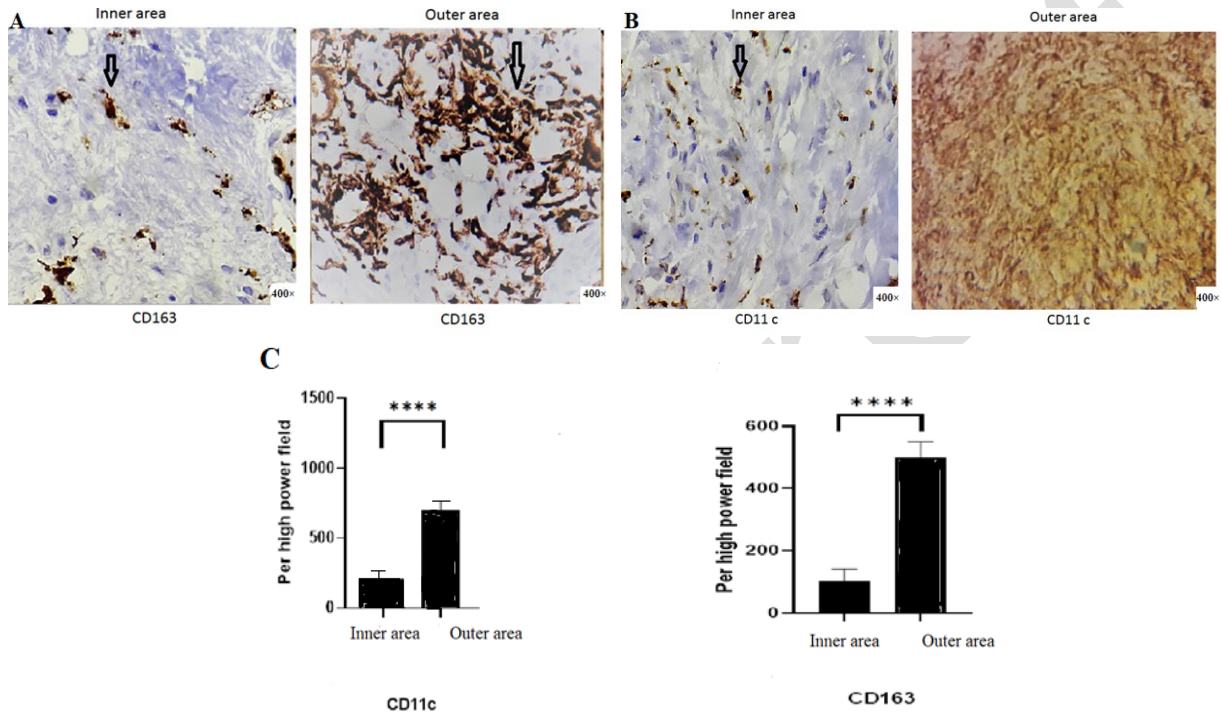

**Fig. 2.** Immunohistochemistry CD163 and CD11c from the inner area toward the outer area of the Carotid artery plaque.

A; Microscopic photos of immunohistochemistry CD163 from the inner area toward the outer area of the Carotid artery plaque 400× magnification

B; Microscopic photos of Immunohistochemistry CD11c from the inner area toward the outer area of the Carotid artery plaque (400× magnification)

C: Increased CD11c expression in the outer area compared to the inner area of the Carotid artery plaque ( $P < 0.0001$  \*\*\*\*), Increased CD163 expression in the outer area compared to the inner area of the Carotid artery plaque ( $P < 0.0001$  \*\*\*\*).



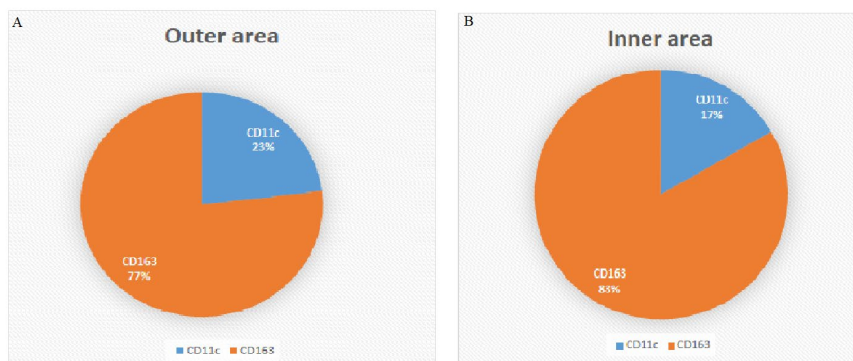

**Fig. 3.** M1 (CD11c) to M2 (CD163) ratio in the outer and inner area of arteries plaque; A: 23% CD11c, 77%CD163 in the outer area of artery plaque B: 17%CD11c and 83%CD163 in the inner area of the Carotid artery plaque



**Increased Extracellular Network of Neutrophils in the Inner Region of the Arteries Plaque Compared to the Outer Region of the Carotid Artery Plaque**

MPO (Myeloperoxidase) MPO is most abundantly expressed in neutrophil granulocytes. The immunohistochemistry results of the Carotid plaque tissues showed that the expression of MPO in the inner region of the Carotid plaque showed a significant increase compared to the outer region ( $P<0.001$ ). Histone 3 H3 In the inner of the Carotid plaque was significantly increased compared to the outer region ( $P<0.0001$ ). It shows an increase in the extracellular

networks of neutrophils, which has a visible increase in the inner region of the Carotid plaque compared to the outer region (Figure 4).

**Increased Expression of PAD4 Protein in the Inner Region of the Tumor Compared to the Outer Region**

Peptidyl arginine deiminase-4 (PAD4) is indispensable for generating neutrophil extracellular traps (NETs). Western blotting showed an increase in the protein level of PAD4 in the inner area compared to the outer area, but there was no statistically significant difference (Figure 5).



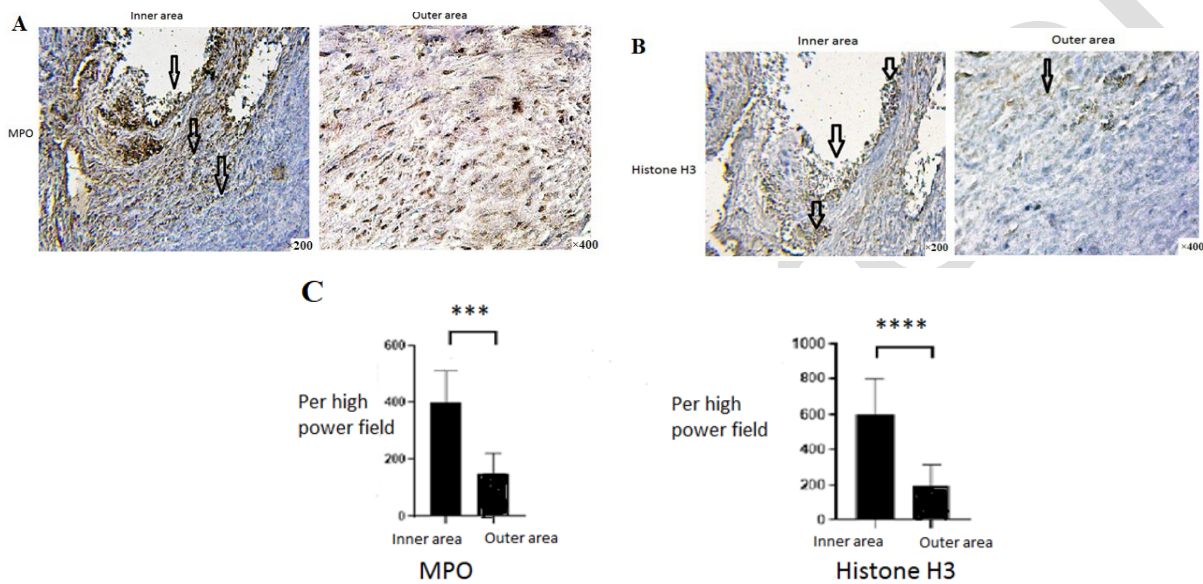

**Fig. 4.** Assessment of NETs in the outer and inner area of the Carotid artery plaque by Immunohistochemistry method  
 A; Microscopic photos of immunohistochemistry MPO from the inner area toward the outer area of the Carotid artery plaque (200× and 400× magnification)  
 B; Microscopic photos of immunohistochemistry histone H3 from the inner area toward the outer area of the Carotid artery plaque (200× and 400× magnification)  
 C; Increased MPO expression in the inner area compared to the outer area of the Carotid artery plaque ( $P<0.001$  \*\*\*), Increased histone H3 expression in the inner area compared to the outer area of the Carotid plaque ( $P<0.0001$ \*\*\*\*).



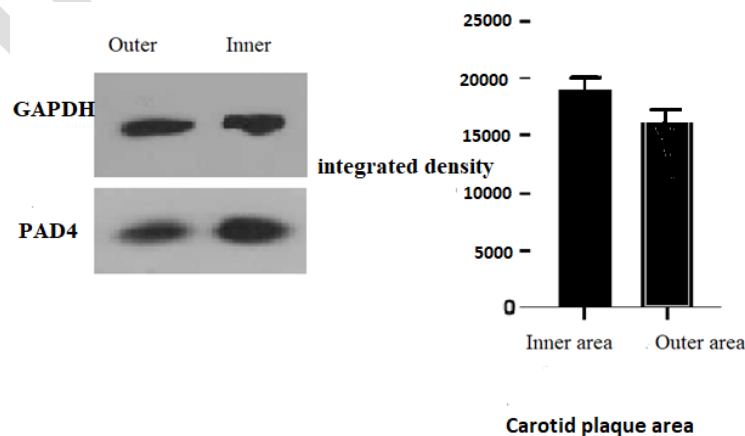

**Fig. 5.** The western blot technique detected the level of PAD4 in the inner and outer areas of Carotid artery plaque.

## Discussion

Results of this study showed that the extracellular neutrophil traps in the inner part of the arteries plaque were significantly increased ( $P < 0.0001$ ), while the number of M1 and M2 macrophages was higher in the inner part compared with the outer part of the arteries plaque ( $P < 0.0001$ ).

In the early coronary atherosclerosis of humans, fatty streaks are developed with extracellular lipid deposition, which is associated with specific proteoglycans in the outer part of established diffuse intimal thickening. When the lipid content of the fatty streaks increases, macrophages are infiltrated toward these lipid deposits to form the intimal thickening as foam cells (14).

Previous studies show that M1 macrophages are predominant in the rupture-prone shoulder parts, while M2 macrophages are predominant in the adventitia. In the atherosclerotic lesions of humans, M2 macrophages are more commonly found in stable cell-rich areas rather than away from the lipid core (15). Comparing human arteries and femoral atherosclerotic plaques showed an increased number of M1 macrophages in the arteries lesion, while M2 macrophages were predominant in the femoral lesions, which indicated that the accumulation of M1 macrophages might be characteristic for symptomatic lesions (16). J. Luran Stöger *et al.*'s histopathological analysis suggested that M1 and M2 macrophages continuously accumulate in the plaques as the lesion severity progresses (17). In the plaque, as a rupture-prone part of the intima, the pro-thromogenic M1 macrophages are the predominant macrophages, though such a predominance is not observed in the fibrous cap regions (17, 18). Remarkably, the vascular adventitia's macrophage content strongly conformed to the M2 phenotype. Thus, both M1 and M2 subtypes of macrophages characterize different stages of plaque development in humans, though they localize with distinct lesion morphological features (19, 20).

Investigating the potential reasons for macrophage dispersion in different parts of the arteries plaques. Possibly, an effective factor may be wall shear stress, i.e., a frictional force exerted parallel to the vascular wall leading to the altered endothelial cell signaling, endothelial phenotype, gene, and protein expression, which leads to a proinflammatory phenotype, reduces the nitric oxide availability and disrupts the extracellular matrix, resulting in plaque development (21, 22). Emerging experimental and clinical data suggests the pathobiology associated with the abnormal wall shear stress leads to the development and progression of atherosclerotic plaques (23). Mat J.

Daemen *et al.*'s study showed that plaque fissures are commonly found in the advanced arteries plaques, which have a grossly normal luminal surface and are associated with fresh hemorrhage in the plaque (24).

It has been shown that neutrophil extracellular traps stimulate the activation of antigen-presenting cells, endothelial cells, and platelets, which leads to a proinflammatory immune response (25). Generally, this finding suggests their presence in the plaques and thrombi and their potentially causative role in promoting the formation of atherosclerotic plaque and arterial thrombosis (25).

Studies suggest the higher usability of the outer layers of the arteries plaques is lower than the inner layers; thus, parts of the plaques may separate and enter the peripheral blood circulation and migrate to the other body parts (26). Also, the inner layer of the arteries plaque plays a key role in plaque development, so the extracellular network accumulation in this area potentially effectively prompts platelet and lipid accumulation and increases the plaque size (27).

Knight *et al.*'s study showed that NET formation might be prevented using chloramine treatment which inhibits PAD4 (playing an important role in NET formation 32), thereby reducing the size of the atherosclerotic plaque and arteries artery thrombosis postponed in the mouse model of atherosclerosis (28, 29).

NETs have great potential for further investigation to find a better treatment for venous thromboembolism and atherosclerosis plaques. Therefore, developing drugs to target extracellular networks, including NETs, in addition to macrophage anti-polarization therapies to M1, which form the plaque cores, may weaken the plaque formation primarily and prevent further plaque expansion and carotid plaque occlusion (30).

## Conclusion

The distribution of NETs and the ratio of macrophages are different in the inner and outer parts of the carotid plaque.

## Acknowledgments

The proposal (2259) was approved by the Medical Ethics Committee (IR.MUMS.MEDICAL.REC.1400.250) of the University of Mashhad Medical Sciences.

## Conflict of Interest

The authors declared no conflict of interest.

## References

1. Skagen K, Skjelland M, Zamani M, Russell D. Unstable carotid artery plaque: new insights and controversies in diagnostics and treatment. *Croat Med J.* 2016;57(4):311-20. [PMID] [PMCID] [DOI:10.3325/cmj.2016.57.311]
2. Insull Jr W. The pathology of atherosclerosis: plaque development and plaque responses to medical treatment. *Am J Med.* 2009;122(1):S3-S14. [DOI:10.1016/j.amjmed.2008.10.013] [PMID]
3. Martinod K, Wagner DD. Thrombosis: tangled up in NETs. *Blood.* 2014;123(18):2768-76. [PMCID] [DOI:10.1182/blood-2013-10-463646] [PMID]
4. Delgado-Rizo V, Martinez-Guzman MA, Iniguez-Gutierrez L, Garcia-Orozco A, Alvarado-Navarro A, Fafutis-Morris M. Neutrophil Extracellular Traps and Its Implications in Inflammation: An Overview. *Front Immunol.* 2017;8:81. [DOI:10.3389/fimmu.2017.00081] [PMID] [PMCID]
5. Lacolley P, Regnault V, Segers P, Laurent S. Vascular Smooth Muscle Cells and Arterial Stiffening: Relevance in Development, Aging, and Disease. *Physiol Rev.* 2017;97(4):1555-617. [DOI:10.1152/physrev.00003.2017] [PMID]
6. Sigala F, Oikonomou E, Antonopoulos AS, Galyfos G, Tousoulis D. Coronary versus carotid artery plaques. Similarities and differences regarding biomarkers morphology and prognosis. *Curr Opin Pharmacol.* 2018;39:9-18. [DOI:10.1016/j.coph.2017.11.010] [PMID]
7. Sternberg Z, Ghanim H, Gillotti KM, Tario JD, Jr., Munschauer F, Curl R, *et al.* Flow cytometry and gene expression profiling of immune cells of the carotid plaque and peripheral blood. *Atherosclerosis.* 2013;229(2):338-47. [PMID] [DOI:10.1016/j.atherosclerosis.2013.04.035]
8. Cho KY, Miyoshi H, Kuroda S, Yasuda H, Kamiyama K, Nakagawara J, *et al.* The phenotype of infiltrating macrophages influences arteriosclerotic plaque vulnerability in the carotid artery. *J Stroke Cerebrovasc Dis.* 2013;22(7):910-8. [DOI:10.1016/j.jstrokecerebrovasdis.2012.11.020] [PMID]
9. Grønholdt M-LM. Ultrasound and lipoproteins as predictors of lipid-rich, rupture-prone plaques in the carotid artery. *Arterioscler Thromb Vasc Biol.* 1999;19(1):2-13. [DOI:10.1161/01.ATV.19.1.2] [PMID]
10. Hofbauer TM, Ondracek AS, Lang IM. Neutrophil Extracellular Traps in Atherosclerosis and Thrombosis. 2020. [DOI:10.1007/164\_2020\_409] [PMID]
11. Moschonas IC, Tselepis AD. The pathway of neutrophil extracellular traps towards atherosclerosis and thrombosis. *Atherosclerosis.* 2019; 288:9-16. [PMID] [DOI:10.1016/j.atherosclerosis.2019.06.919]
12. Katakami N. Mechanism of Development of Atherosclerosis and Cardiovascular Disease in Diabetes Mellitus. *J Atheroscler Thromb.* 2018;25(1):27-39. [DOI:10.5551/jat.RV17014] [PMID] [PMCID]
13. Palmer O. Non-Invasive Venous Thrombus Composition and Therapeutic Response by Multiparametric MRI 2019.
14. Nakagawa K, Nakashima Y. Pathologic intimal thickening in human atherosclerosis is formed by extracellular accumulation of plasma-derived lipids and dispersion of intimal smooth muscle cells. *Atherosclerosis.* 2018;274:235-42. [DOI:10.1016/j.atherosclerosis.2018.03.039] [PMID]
15. Peled M, Fisher EA. Dynamic Aspects of Macrophage Polarization during Atherosclerosis Progression and Regression. *Front Immunol.* 2014;5:579. [DOI:10.3389/fimmu.2014.00579] [PMID] [PMCID]
16. de Gaetano M, Crean D, Barry M, Belton O. M1- and M2-Type Macrophage Responses Are Predictive of Adverse Outcomes in Human Atherosclerosis. *Front Immunol.* 2016;7:275. [DOI:10.3389/fimmu.2016.00275] [PMID] [PMCID]
17. Stöger JL, Gijbels MJ, van der Velden S, Manca M, van der Loos CM, Biessen EA, *et al.* Distribution of macrophage polarization markers in human atherosclerosis. *Atherosclerosis.* 2012;225(2):461-8. [PMID] [DOI:10.1016/j.atherosclerosis.2012.09.013]
18. Shiomi M, Yamada S, Ito T. Atheroma stabilizing effects of simvastatin due to depression of macrophages or lipid accumulation in the atheromatous plaques of coronary plaque-prone WHHL rabbits. *Atherosclerosis.* 2005;178(2): 287-94. [DOI:10.1016/j.atherosclerosis.2004.10.024] [PMID]
19. Psaltis PJ, Puranik AS, Spoon DB, Chue CD, Hoffman SJ, Witt TA, *et al.* Characterization of a resident population of adventitial macrophage progenitor cells in postnatal vasculature. *Circ Res.* 2014;115(3):364-75. [PMID] [DOI:10.1161/CIRCRESAHA.115.303299]
20. Tinajero MG, Gotlieb AI. Recent developments in vascular adventitial pathobiology: the dynamic adventitia as a complex regulator of vascular disease. *Am J Pathol.* 2020;190(3):520-34. [DOI:10.1016/j.ajpath.2019.10.021] [PMID]
21. Rouhanizadeh M, Takabe W, Ai L, Yu H, Hsiai T. Monitoring oxidative stress in vascular

- endothelial cells in response to fluid shear stress: from biochemical analyses to micro- and nanotechnologies. *Methods Enzymol.* 2008;441: 111-50. [[DOI:10.1016/S0076-6879\(08\)01207-X](https://doi.org/10.1016/S0076-6879(08)01207-X)]
22. Chen FH, Chiang CS, Wang CC, Tsai CS, Jung SM, Lee CC, *et al.* Radiotherapy decreases vascular density and causes hypoxia with macrophage aggregation in TRAMP-C1 prostate tumors. *Clin Cancer Res.* 2009;15(5):1721-9. [[DOI:10.1158/1078-0432.CCR-08-1471](https://doi.org/10.1158/1078-0432.CCR-08-1471)] [[PMID](#)] [[PMCID](#)]
  23. Chiu JJ, Chien S. Effects of disturbed flow on vascular endothelium: pathophysiological basis and clinical perspectives. *Physiol Rev.* 2011;91(1):327-87. [[DOI:10.1152/physrev.00047.2009](https://doi.org/10.1152/physrev.00047.2009)] [[PMID](#)] [[PMCID](#)]
  24. Daemen MJ, Ferguson MS, Gijzen FJ, Hippe DS, Kooi ME, Demarco K, *et al.* Carotid plaque fissure: An underestimated source of intraplaque hemorrhage. *Atherosclerosis.* 2016;254:102-8. [[DOI:10.1016/j.atherosclerosis.2016.09.069](https://doi.org/10.1016/j.atherosclerosis.2016.09.069)] [[PMID](#)] [[PMCID](#)]
  25. Fousert E, Toes R, Desai J. Neutrophil Extracellular Traps (NETs) Take the Central Stage in Driving Autoimmune Responses. *Cells.* 2020;9(4):915. [[DOI:10.3390/cells9040915](https://doi.org/10.3390/cells9040915)] [[PMID](#)] [[PMCID](#)]
  26. Bentzon JF, Otsuka F, Virmani R, Falk E. Mechanisms of plaque formation and rupture. *Circ Res.* 2014;114(12):1852-66. [[PMID](#)] [[DOI:10.1161/CIRCRESAHA.114.302721](https://doi.org/10.1161/CIRCRESAHA.114.302721)]
  27. Camaré C, Pucelle M, Nègre-Salvayre A, Salvayre R. Angiogenesis in the atherosclerotic plaque. *Redox Biol.* 2017;12:18-34. [[PMCID](#)] [[DOI:10.1016/j.redox.2017.01.007](https://doi.org/10.1016/j.redox.2017.01.007)] [[PMID](#)]
  28. Knight JS, Subramanian V, O'Dell AA, Yalavarthi S, Zhao W, Smith CK, *et al.* Peptidylarginine deiminase inhibition disrupts NET formation and protects against kidney, skin and vascular disease in lupus-prone MRL/lpr mice. *Ann Rheum Dis.* 2015;74(12):2199-206. [[DOI:10.1136/annrheumdis-2014-205365](https://doi.org/10.1136/annrheumdis-2014-205365)] [[PMID](#)] [[PMCID](#)]
  29. Knight JS, Luo W, O'Dell AA, Yalavarthi S, Zhao W, Subramanian V, *et al.* Peptidylarginine deiminase inhibition reduces vascular damage and modulates innate immune responses in murine models of atherosclerosis. *Circ Res.* 2014;114(6):947-56. [[PMID](#)] [[PMCID](#)] [[DOI:10.1161/CIRCRESAHA.114.303312](https://doi.org/10.1161/CIRCRESAHA.114.303312)]
  30. Glunt KD, Coetzee M, Huijben S, Koffi AA, Lynch PA, N'Guessan R, *et al.* Empirical and theoretical investigation into the potential impacts of insecticide resistance on the effectiveness of insecticide-treated bed nets. *Evol Appl.* 2018;11(4):431-41. [[DOI:10.1111/eva.12574](https://doi.org/10.1111/eva.12574)] [[PMID](#)] [[PMCID](#)]

#### How to Cite This Article

Saberianpour SH, Saeed Modaghegh M H, Kamyar M M. Assessment of Neutrophil extracellular traps (NETs) and Macrophage Ratio in the inner and outer area of Carotid artery Stenosis. *Iran J Pathol.* 2022; 17(4): 406-412.  
doi: 10.30699/ijp.2022.538238.2713