Iranian Journal of Pathology | ISSN: 2345-3656

Prominent Cold Nodule in Multinodular Goiter Revealed to Be Thyrolipoma: A Case Report

Maryam Kadivar¹, Parnian Kheirkhah Rahimabad^{2*}, Sareh Salarinejad¹

Dept. of Pathology, Rasoul Akram Hospital, Iran University of Medical Sciences, Tehran, Iran
School of Medicine, Iran University of Medical Sciences, Tehran, Iran

KEYWORDS	ABSTRACT
Thyrolipoma Thyroid Gland Adenolipoma Histopathology	The presence of adipose tissue in the thyroid gland is a rare finding. Thyrolipoma or adenolipoma of the thyroid is a benign, encapsulated lesion of the thyroid composed of variable amounts of fat and glandular elements. This report presents a case of thyrolipoma in a 69-yr-old female presenting with neck swelling and respiratory distress. Differential diagnosis of the fat-containing thyroid lesion is also presented. Differentiation of the condition from similar lesions is necessary for accurate diagnosis of thyrolipoma
Article Info	
Received 07 Sep 2015;	
Accepted 23 Jun 2016;	
Published Online 24 Dec 2016;	

Tel: +98(21)9127787593 Email: <u>parniankheirkhah@gmail.com</u>

Copyright © 2017, IRANIAN JOURNAL OF PATHOLOGY. This is an open-access article distributed under the terms of the Creative Commons Attribution-noncommercial 4.0 International License which permits copy and redistribute the material just in noncommercial usages, provided the original work is properly cited.

Introduction

Thyrolipomas are rare, benign, encapsulated lesions of the thyroid gland containing mature adipose tissue (1-3). Patients with thyrolipoma are usually euthyroid and present with neck enlargement with or without symptoms of compression (1, 4). Differentiating thyrolipoma from its mimics is important in two ways. First, the rarity and diversity of thyroid fat-containing lesions make the differential diagnosis challenging (4). Second, differential diagnosis also includes malignant lesions (3, 5-7).

This report presents a case of thyrolipoma in a 69-yr-old female presenting with a 5-yr history of neck enlargement and respiratory distress. Differential diagnosis of the condition is also discussed.

Case report

A 69-yr-old female presented with a 5-yr history of neck swelling caused by thyroid enlargement that had rapidly increased in size over the previous several months. She complained of orthopnea and dyspnea on exertion and was admitted for recent exacerbation of respiratory distress. The patient was a known case of hyperthyroidism on suppression therapy. No risk factor or suspicious history for amyloidosis was detected.

On physical examination, the patient had bilateral nodular enlargement of the thyroid gland. No lymphadenopathy detected. was Ultrasonography revealed that the thyroid was enlarged diffusely with a heterogeneous echotexture. Multiple echogenic lesions were found throughout the right lobe with the largest lesion measuring 1.8×1 cm. Thyroid scan revealed asymmetrical enlargement of the thyroid gland with a prominent cold nodule located in the lower portion of the right thyroid lobe. No retrosternal extension of the thyroid was found. Fine-needle aspiration of the right lobe showed normal follicular cells and colloid. Based on the clinical and imaging findings, a diagnosis of multinodular goiter with obstructive

symptoms was made. The patient underwent a total thyroidectomy and the specimen was submitted for histopathological study.

The thyroid specimen measured $11 \times 10 \times 9$ cm and weighed 290 gr. Cut sections showed multiple variable-sized nodules with areas of hemorrhage and cystic changes. One nodule was yellow and rubbery with a smooth regular outline measuring 2 cm at the greatest diameter in the right lower pole of thyroid (Fig. 1). Microscopic examination of the latter nodule revealed colloid-filled thyroid follicles lined by cuboidal cells with minimal variation in size in the presence of intermixed mature adipose tissue in the interfollicular stroma (Fig. 2).

The surrounding thyroid tissue showed multinodular goiter. No vascular or capsular invasion was identified. No lymphocytic infiltration, follicular destruction, or amyloid deposition was noted. No focus of papillary carcinoma was detected. A diagnosis of adenolipoma of the thyroid gland (thyrolipoma or thyroid hamartoma) in association with multinodular goiter was rendered

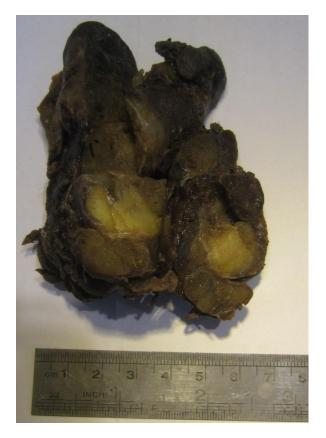

Fig. 1. Gross resected specimen shows an enlarged thyroid gland with a yellowish nodule on the cut surfaces

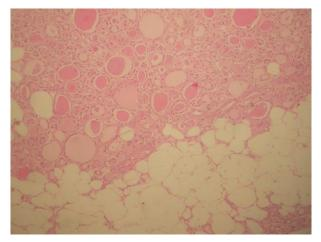

Fig 2. Microscopic examination of the encapsulated nodule shows the interface between thyroid follicles and mature adipose tissue (H&E staining 40x).

Discussion

A few adipocytes may be seen occasionally in a gland in subcapsular normal thyroid and perivascular areas or in fibrous septa; however, the presence of adipose tissue intermixed with thyroid follicles is a rare finding associated with the fatcontaining lesions of the thyroid (3-5, 8). Several theories have been proposed to explain the origin of adipose tissue in the thyroid gland. Some consider these lesions to be developmental anomalies resulting from entrapment of fat tissue during encapsulation of the thyroid (1, 2, 5, 9). This theory can explain the presence of intrathyroid fat in some congenital goiters, but not in acquired lesions (5, 10). Another theory considers intrathyroid fat as stromal fibroblast metaplasia resulting from tissue hypoxia or senile involution, as in other organs (2, 4, 5, 10). The metaplasia theory explains the fatcontaining lesions in certain diseases of thyroid, such as amyloidosis and colloid goiter (5).

Differential diagnosis of fat-containing thyroid lesions includes a variety of disorders categorized as: (I) lesions containing macroscopic fat tissue, such as thyrolipoma, thyrolipomatosis, parathyroid lipoma, amyloid goiter, lymphocytic thyroiditis, Graves' disease, encapsulated papillary carcinoma, and liposarcoma; and (II) lesions containing microscopic intracellular fat vacuoles (clear cell or lipid-rich neoplasms) (5, 9). Thyrolipoma is a wellcircumscribed encapsulated follicular adenoma of the thyroid gland containing adipocytes; whereas, lipomatosis of thyroid is marked by diffuse infiltration of adipose tissue in the thyroid stroma rather than a single focus with no evidence of encapsulation (4, 9, 11). It usually presents at an earlier age as a diffusely enlarged thyroid (5, 9).

thyroid lesions Fat-containing such as thyrolipoma and thyrolipomatosis can be confused with parathyroid tissue. Parathyroid tissue could be found in the thyroid gland as a derivative of branchial pouches (4). Additionally, fat-containing thyroid lesions could be found as extrathyroidal nodules and could be mistaken for parathyroid lesions (4). While, positive immunostaining for parathormone (PTH) and the presence of cytoplasmic glycogen are seen in parathyroid tissue, positive thyroglobulin supports thyroid tissue (2, 4, 5, 12). Intrathyroid thymic lipoma is another lesion mistaken for thyrolipoma because it can present as a single thyroid nodule containing fat. In the present case, the nodule was composed of native thyroid tissue intermixed with adipocytes; thus, no origin other than thyroid was suggested. However, the diagnoses of parathyroid and intrathyroid thymic lipoma can be ruled out by a positive result of thyroglobulin immunostaining in difficult cases (5, 8).

Heterotopic nests of adipocytes are distinguished by their limited subcapsular location (4, 12). Amyloid goiter is almost always associated with systemic amyloidosis and can be easilv distinguished from other lesions by Congo red or crystal violet staining showing evident amyloid deposition (4, 12). Lipid-rich clear cell adenoma is characterized by massive steatosis of follicular cells with small round nuclei and foamy cytoplasm (4, 12). Immunostaining for thyroglobulin is useful for defining the origin of these vacuolated follicular cells (12).

Fat infiltration can also occur in lymphocytic thyroiditis (5). Lymphocytic thyroiditis shows extensive lymphocytic infiltrate with germinal centers that destroys thyroid follicles (13). Antithyroid autoantibodies are positive in this diffuse inflammatory condition (5, 13). Malignant neoplasms can also present as thyroidal fatcontaining lesions. Thyroid liposarcomas are rare and manifest as fast-growing masses with aggressive clinical features (5, 6). Encapsulated papillary carcinoma with an unusual lipomatous component in the stroma is an extremely rare tumor, only described in a few cases in the literature (5, 8).

In the current case, microscopic examination of the resected specimen revealed multinodular goiter with a prominent well-circumscribed nodule containing follicles, lined by cuboidal cells, with minimal variation in size intermixed with mature adipocytes. There was no evidence of cytoplasmic glycogen, amyloid deposition, follicular destruction, or lymphocytic infiltration. No foci of papillary carcinoma were detected; therefore, a diagnosis of adenolipoma of the thyroid gland (thyrolipoma) in association with multinodular goiter was rendered.

Thyrolipoma is a peculiar, rare, and benign lesion of the thyroid gland. Thyrolipoma must be considered in the differential diagnosis of any mass of the thyroid gland with an adipose component in its histology.

Conflict of Interests

The authors declare that there is no Conflict of Interests.

References

1. Gupta A, Mathur SK, Batra C. Adenolipoma of the thyroid gland. Indian J Pathol Microbiol 2008; 51(4):521-2.

2. Daboin KP, Ochoa-Perez V, Luna MA. Adenolipomas of the head and neck: analysis of 6 cases. Ann Diagn Pathol 2006; 10(2):72-6.

3. Demirpolat G, Guney B, Savas R, Tuncay G, Alper H, Sener RN. Radiologic and cytologic findings in a case of thyrolipoma. AJNR Am J Neuroradiol 2002; 23(10):1640-1.

4. Ge Y, Luna MA, Cowan DF, Truong LD, Ayala AG. Thyrolipoma and thyrolipomatosis: 5 case reports and historical review of the literature. Ann Diagn Pathol 2009; 13(6):384-9.

5. Borges A, Catarino A. Case 53: adenolipoma of the thyroid gland. Radiology 2002; 225(3):746-50.

6. Kim HS, Yun KJ. Adenolipoma of the thyroid gland: report of a case with diagnosis by fine-needle aspiration cytology. Diag Cytopathol 2008; 36(4):253-6.

7. Gupta R, Arora R, Sharma A, Dinda AK. Diffuse lipomatosis of the thyroid gland: a pathologic curiosity. Indian J Pathol Microbiol 2009; 52(2):215-6.

8. Sanuvada RV, Chowhan AK, Rukmangadha N, Patnayak R, Yootla M, Amancharla LY. Thyrolipomatosis: an inquisitive rare entity. Gland Surg 2014 ; 3(4):E6-9.

9. Vaid S, Unune N, Shukla R, Kale K, Karnik S, Vaid N. Diffuse lipomatous infiltration of thyroid gland: A rare cause of painless aymptomatic enlargement of the gland. Eur J Radiol 2010; 75(1):e9-e11.

10. Arslan A, Alic B, Uzunlar AK, Buyukbayram H, Sari I. Diffuse lipomatosis of thyroid gland. Auris Nasus Larynx 1999; 26(2):213-5.

11. Kitagawa W, Kameyama K, Tamai S, Shimizu K, Ito K, Akasu H, et al. Adenolipoma of the thyroid gland: report of a case. Surg Today 2004; 34(7):593-6.

12. Dere Y, Aksoy AltınboÄŸa Al, Sarı Al, SadullahoÄŸlu C. Thyroid lesions containing mature adipose tissue: 7 case reports. Pamukkale Tıp Dergisi; 2011 4(2):100-4.

13. Bhatia A, Rajwanshi A, Dash RJ, Mittal BR, Saxena AK. Lymphocytic thyroiditis--is cytological grading significant? A correlation of grades with clinical, biochemical, ultrasonographic and radionuclide parameters. Cytojournal 2007; 4:10.

How to Cite This Article:

Kadivar M, Kheirkhah Rahimabad P, Salarinejad S. Prominent Cold Nodule in Multinodular Goiter Revealed to Be Thyrolipoma: A Case Report. Iranian Journal of Pathology. 2016;11(5):456-459.